

INTERNAL PARASITES OF DOGS AND CATS



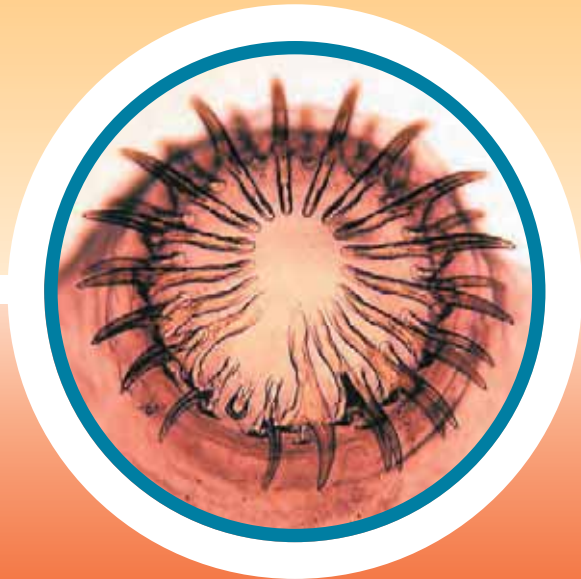

DIAGNOSTIC MANUAL

Developed with Dr. Byron Blagburn
College of Veterinary Medicine
Auburn University



Throughout this manual, you will find icons that indicate the species affected by individual parasites (see definitions for the species icons below), plus drawings that provide relative size comparisons. In each key, a simple drawing of the parasite being discussed will be shown next to a *Toxocara* spp. egg drawing.



Indicates the parasite infects dogs.

Indicates the parasite infects cats.

Indicates the parasite infects raccoons.

Indicates that one or more stages in the life cycle of the parasite can infect humans.

Parasitology is a fascinating field, especially when exploring the intricate mechanisms by which parasites propagate. In the fast-paced veterinary clinic environment, the study of parasitology too often becomes routine and mundane—we simply perform yet another fecal examination and dutifully record the results.

We invite you to step out of this routine and rediscover the amazing life cycles of these remarkable organisms. Challenge yourself to not only identify a hookworm egg by genus alone, but by species. Explore the complex relationships between parasites and their intermediate and definitive hosts.

This diagnostic manual is designed to be an informative source for the identification and exploration of internal parasites. To be of most benefit to veterinarians and technicians, the manual was designed to be convenient and easy to use. As you'll see, the parasites described in this manual have been divided into two groups according to the material (i.e., feces or blood) tested for infection. Additional sections are devoted to pseudoparasites, parasite life cycles and practical, time-saving diagnostic procedures. In addition, you will find guidelines for parasite prevention in dogs and cats developed by the Companion Animal Parasite Council, plus a handy index.

All of the information provided here is brief and to the point. Wherever possible, symbols are used to convey key information (see the key at left).

We would like to acknowledge Professor Byron Blagburn, Department of Pathobiology, College of Veterinary Medicine, Auburn University, for providing astute technical assistance and one-of-a-kind illustrative material for this manual.

Novartis is pleased to provide you with this laboratory manual to assist with diagnosis of common parasites in dogs and cats. We hope it will further aid your fecal examinations and parasite identification. Please use this manual to help educate your clients on the risks and prevention of internal parasites. We are honored to work with you toward the most important goal: a happy, healthy pet.

Jason Drake, DVM
Director of Professional Services
Novartis Animal Health US, Inc.

Dr. France Gagné
National Director, Professional Services
Novartis Animal Health Canada Inc.



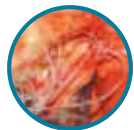

Parasites found in blood

5

Nematodes

6



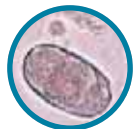

Parasites found in feces

9

Parasites of the gastrointestinal tract

Cestodes

10

Nematodes

16

Protozoa

24

Parasites of the respiratory tract

Nematodes

28

Trematodes

29

Parasites of the urinary tract

Nematodes

30



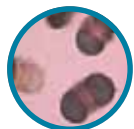

Pseudoparasites

31



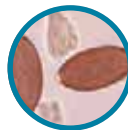

Parasite life cycles

37

Feline

38

Canine

45



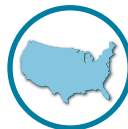

Parasite prevalence

57



Diagnostic techniques

61

Direct smear

62

Sedimentation

63

Flotation

64

Centrifugation

65



Companion Animal Parasite Council (CAPC) guidelines

69

Index

72

PARASITES FOUND IN **BLOOD**

Nematodes

Acanthocheilonema

(Dipetalonema) reconditum

6

Dirofilaria immitis

7



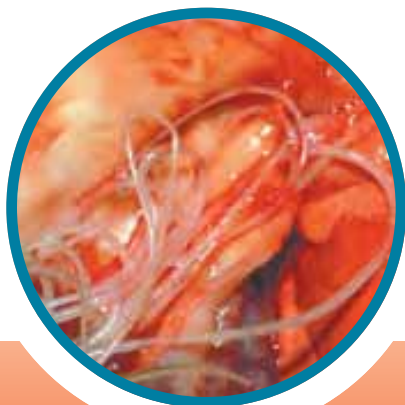

Acanthocheilonema (Dipetalonema) reconditum



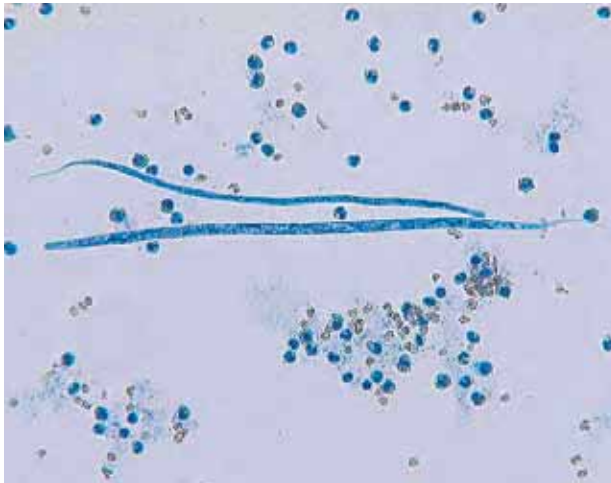

Note the characteristic smaller size and blunt anterior end of microfilariae of *A. reconditum* (top) and the characteristic tapering anterior end of microfilariae of *D. immitis* (bottom).



Characteristics of microfilariae of *D. immitis* and *A. reconditum*

	<i>Dirofilaria immitis</i>	<i>Acanthocheilonema reconditum</i>
Length	307–322 μm (310 μm average)	246–293 μm (280 μm average)
Width ($\frac{1}{3}$ of length from anterior end)	6.1–7.2 μm	4.7–5.8 μm
Shape of head	Tapered	Blunted
Cellularity of anterior end	Cellular	Clear space
Condition of tail	Straight	Button hook shaped in some (artifact of formalin fixation)
Motility in direct smear of anticoagulated whole blood	Stationary	Progressive (tends to move out of field of view)

Dirofilaria immitis



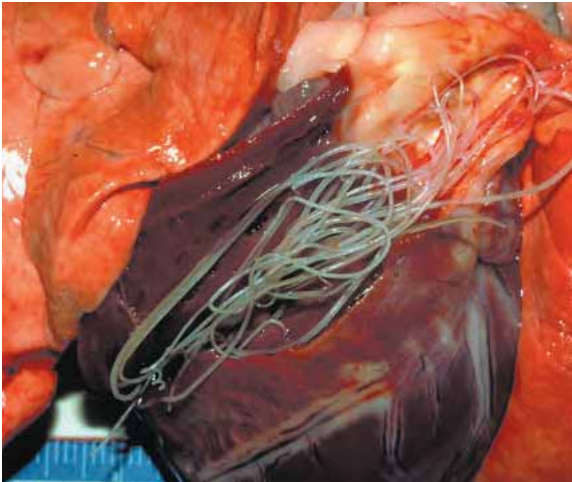

Adult *D. immitis* in the right ventricle of the heart.



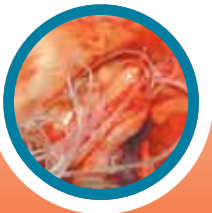

Dirofilaria immitis



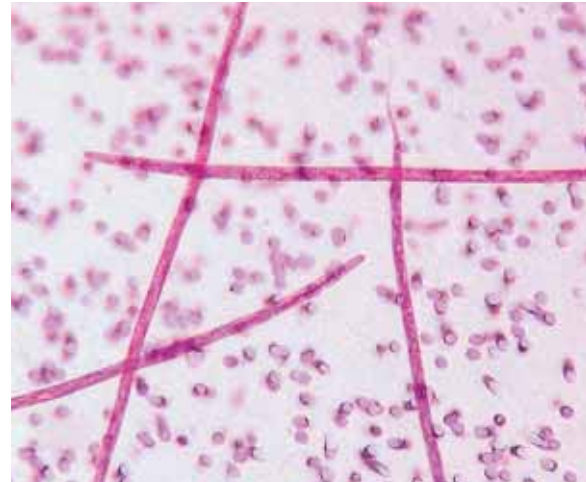

Microfilariae of *D. immitis* as seen on a membrane filtration test. Note: Circulating microfilariae are very rarely observed in the cat.

PARASITES FOUND IN **FECES**

PARASITES OF THE GASTROINTESTINAL TRACT

Cestodes

<i>Dipylidium caninum</i>	10
<i>Echinococcus</i> spp.	14
<i>Taenia</i> spp.	15

Nematodes

<i>Ancylostoma caninum</i>	16
<i>Ancylostoma tubaeforme</i>	17
<i>Uncinaria stenocephala</i>	18
<i>Physaloptera</i> spp.	20
<i>Toxascaris leonina</i>	21
<i>Toxocara canis</i>	21
<i>Toxocara cati</i>	21
<i>Baylisascaris procyonis</i>	22
<i>Trichuris vulpis</i>	23

Protozoa

<i>Giardia</i> spp.	24
<i>Isospora</i> (<i>Cystoisospora</i>) spp.	25
<i>Toxoplasma gondii</i>	27
<i>Cryptosporidium</i> spp.	27

PARASITES OF THE RESPIRATORY TRACT

Nematodes

<i>Aelurostrongylus abstrusus</i>	28
<i>Eucoleus</i> (<i>Capillaria</i>) <i>aerophilus</i>	28

Trematodes

<i>Paragonimus kellicotti</i>	29
-------------------------------	----

PARASITES OF THE URINARY TRACT

Nematodes

<i>Pearsonema</i> (<i>Capillaria</i>) <i>feliscati</i>	30
<i>Pearsonema</i> (<i>Capillaria</i>) <i>plica</i>	30



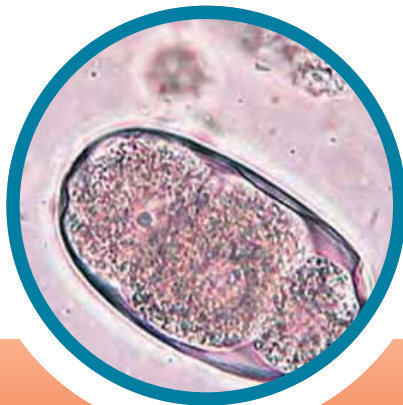

PARASITES FOUND IN **FECES**

INTERNAL PARASITES OF DOGS AND CATS

PARASITES OF THE **GASTROINTESTINAL TRACT** – CESTODES



Dipylidium caninum



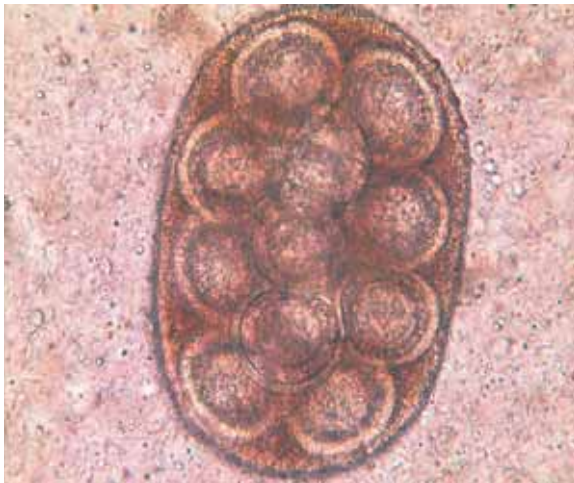

Egg packet of *D. caninum*



Dipylidium caninum



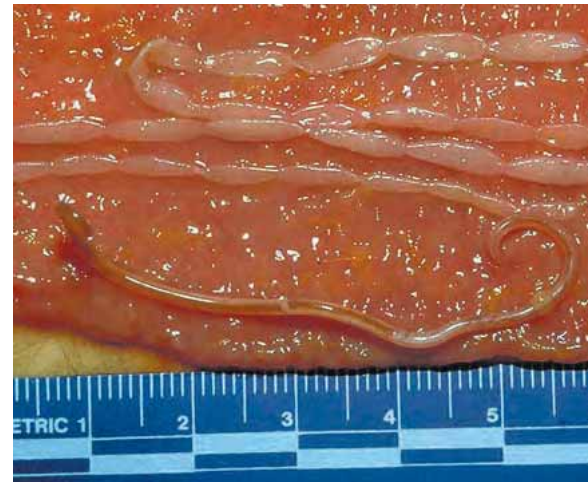

Comparison of adult *D. caninum* with a canine roundworm.

Parasites of the **GASTROINTESTINAL TRACT** – CESTODES

Dipylidium caninum



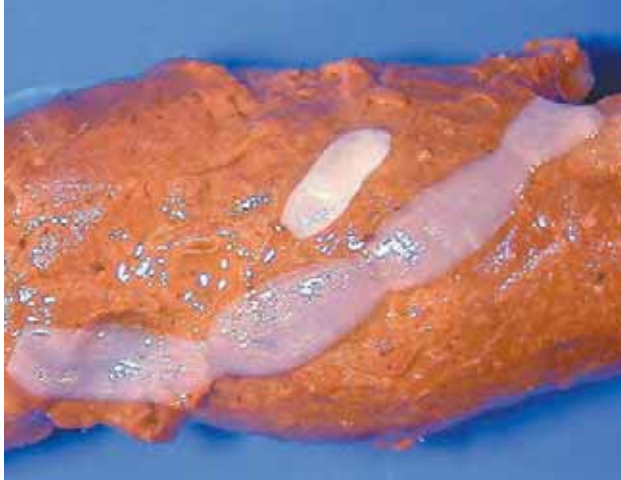

Adult *D. caninum*. Note that the segments are longer than they are wide. Dried proglottids (segments) are sometimes brought in for identification by pet owners.



Dipylidium caninum



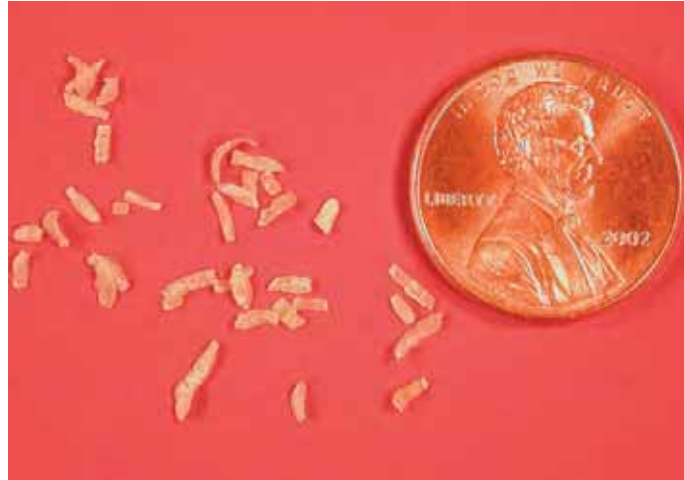

Dried *D. caninum* segments; sometimes found by pet owners.

Comparison of common tapeworms in dogs and cats

	<i>Dipylidium caninum</i>	<i>Taenia pisiformis</i> *
Common name	Cucumber seed tapeworm	Dog - Rabbit tapeworm
Definitive host	Dog, cat, rarely humans	Dog
Intermediate host	Fleas, lice	Rabbits
Size	Small; 0.2–0.8 meters (0.6–2.6 feet)	Large; 0.6–2 meters (1.9–6.6 feet)
Structure of head	Small rostellum (attachment device) armed with many small hooks; rostellum is surrounded by 4 suckers	Large rostellum with a double row of large hooks; rostellum is surrounded by 4 suckers
Structure of mature/ gravid proglottids (tapeworm segments)	Oblong (resemble cucumber seed), with two sets of reproductive organs opening into bilateral pores; proglottids are often motile. Dried proglottids resemble rice grains.	Mature proglottids are square to rectangular, with a single set of reproductive organs opening into alternating unilateral pores. Gravid proglottids tend to be rectangular and more elongated.
Structure of eggs	Individual eggs consist of a hexacanth (6-hooked) embryo within a thin embryophore (shell); individual eggs are contained in packets of 3–30 eggs. Egg packets (200–300 µm) are passed in feces or retained within proglottids.	Individual eggs consist of a hexacanth embryo within a radially striated embryophore. Eggs (30–40 µm) are usually passed individually in feces. Eggs of <i>T. pisiformis</i> cannot be distinguished from eggs of other <i>Taenia</i> spp., or from those of <i>Echinococcus</i> spp.
Zoonotic potential	Yes, usually small children	No
Disease potential in dogs or cats	Both <i>Dipylidium</i> and <i>Taenia</i> tapeworms are generally nonpathogenic to dogs or cats. Rarely, heavy infections can cause soft or diarrheic feces, restlessness, abdominal pain, dull coat, and excessive grooming of the perineum due to pruritus. <i>Dipylidium caninum</i> can infect humans, particularly small children, resulting in similar clinical signs.	

*A similar tapeworm, *Taenia* (syn. *Hydatigera*) *taeniaeformis* infects cats. It resembles *T. pisiformis*.

Selected tapeworms of veterinary importance

Tapeworm Species	Definitive Hosts*	Intermediate Hosts	Larval Stage; Site of Larval Tapeworm Development
<i>Dipylidium caninum</i>	Canids, felids, rarely humans	Flea, louse	Cysticercoid; body cavity of insects
<i>Taenia pisiformis</i>	Canids	Rabbits	Cysticercus; abdominal cavity and liver of rabbits
<i>Taenia hydatigena</i>	Canids	Livestock	Cysticercus; abdominal cavity and liver of livestock
<i>Taenia ovis</i>	Canids	Sheep, goats	Cysticercus; musculature of intermediate hosts
<i>Taenia multiceps</i>	Canids	Sheep, cattle, humans	Coenurus; brain and spinal cord of intermediate hosts
<i>Taenia serialis</i>	Canids	Rabbits, rodents, rarely humans	Coenurus; connective tissue of rabbits, rodents and rarely humans
<i>Taenia taeniaeformis</i>	Felids	Rodents	Strobilocercus; liver of rodents
<i>Mesocestoides</i> spp.	Canids, felids	Coprophilic insect or mite (1st host); mammals, reptiles, frogs, birds (2nd host)	Tetrathyridium in insect or mite and in abdominal cavity and liver of vertebrates
<i>Echinococcus granulosus</i>	Canids	Livestock, humans	Unilocular hydatid cyst; liver, lungs
<i>Echinococcus multilocularis</i>	Canids, rarely felids	Rodents, humans, rarely pig, horse	Multilocular hydatid; liver, lungs
<i>Spirometra mansonoides</i>	Felids, canids, raccoons	Copepods (1st host); many vertebrates except fish (2nd hosts)	Proceroid (body cavity of copepods); plerocercoid (body musculature and subcutaneous fascia of vertebrates)
<i>Diphyllbothrium latum</i>	Humans, canids, felids, porcids	Copepods (1st host); fish (2nd host); several paratenic hosts	Proceroid (body cavity of copepods); plerocercoid (abdominal cavity, musculature of fish)

*All tapeworms inhabit the small intestine of the definitive host.

Parasites of the **GASTROINTESTINAL TRACT** – CESTODES



Echinococcus spp.



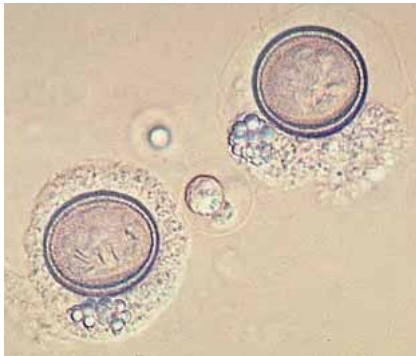

Eggs of *E. granulosus*



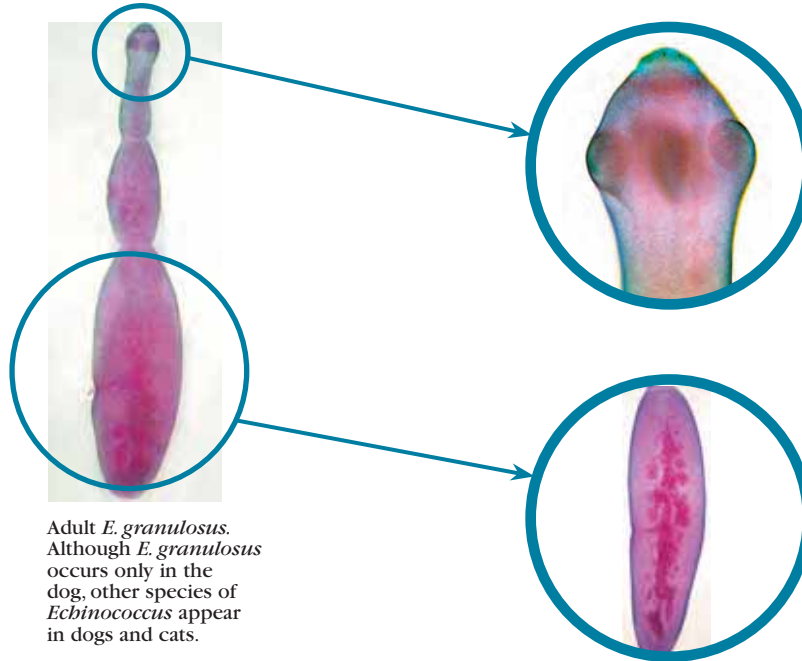

Adult *E. granulosus*. Although *E. granulosus* occurs only in the dog, other species of *Echinococcus* appear in dogs and cats.

Parasites of the **GASTROINTESTINAL TRACT** – CESTODES



Taenia spp.



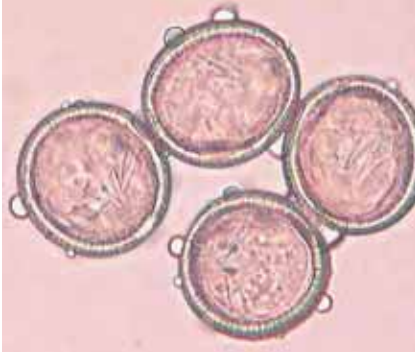

Eggs of *T. pisiformis*
Note: Cats are host to
other *Taenia* spp.



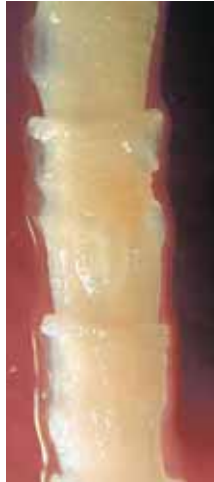

Adult *T. pisiformis*.
Note the difference in
segment shape compared
to adult *D. caninum*.

Parasites of the **GASTROINTESTINAL TRACT** – NEMATODES



Ancylostoma caninum



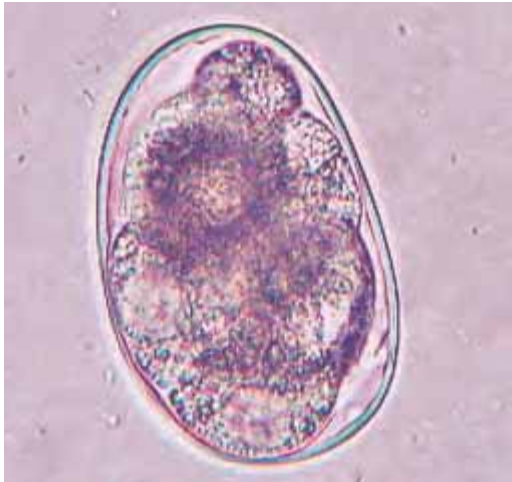

Egg of *A. caninum*



Ancylostoma caninum



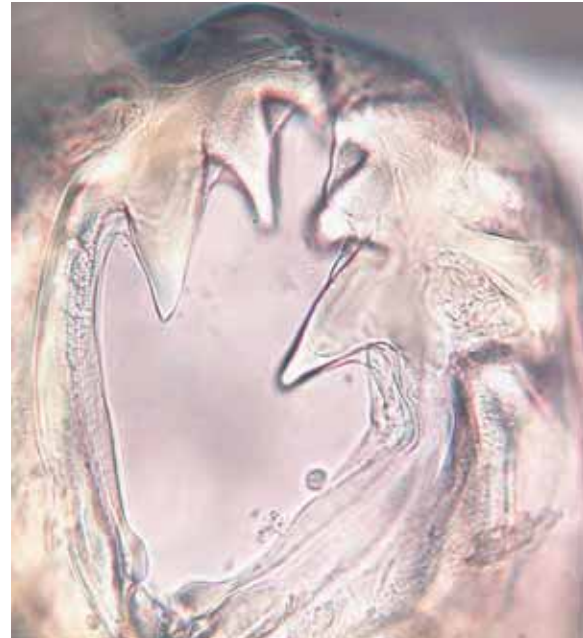

Anterior end of adult *A. caninum*.
Note the three pairs of ventral teeth.

Parasites of the **GASTROINTESTINAL TRACT** – NEMATODES



Ancylostoma tubaeforme



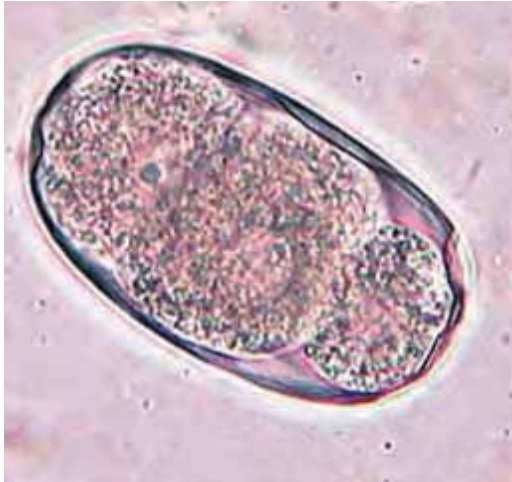

Egg of *A. tubaeforme*



Parasites of the **GASTROINTESTINAL TRACT** – NEMATODES



Uncinaria stenocephala



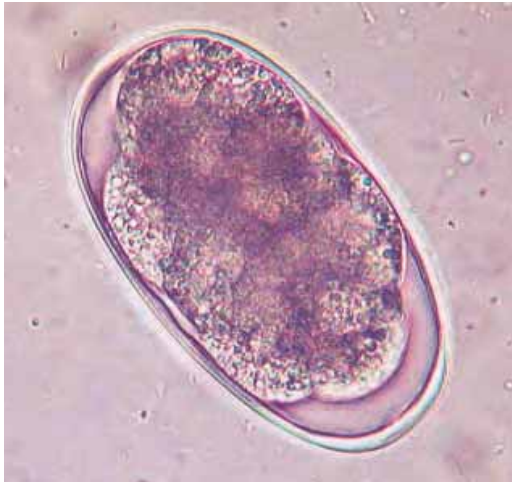

Egg of *U. stenocephala*



Uncinaria stenocephala



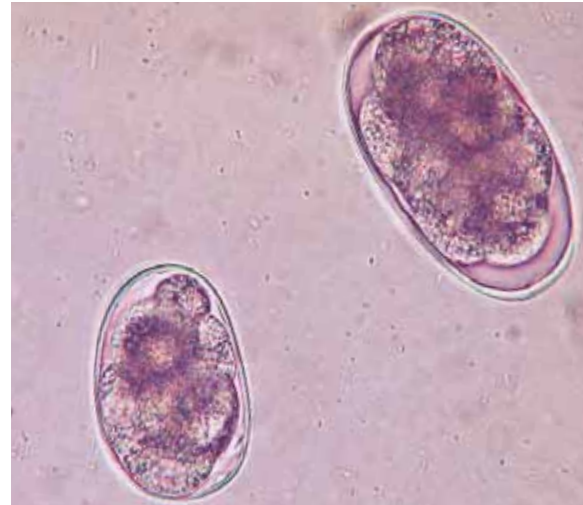

Note the differences in size between *U. stenocephala* (upper right) and *A. caninum* (lower left).



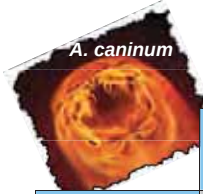

CANINE HOOKWORMS^{1,2}

	<i>Ancylostoma caninum</i>	<i>Uncinaria stenocephala</i>	<i>Ancylostoma braziliense</i>
Infection	➤ Ingestion of 3rd stage larvae from contaminated environment ➤ Larval penetration of the skin ➤ Ingestion of other vertebrate hosts with infective larvae in their tissues ➤ Transmammary transmission of larvae is an important route of infection for <i>A. caninum</i>		
Prepatent Period	14 to 21 days (nursing puppies may shed eggs in 10 to 12 days)	13 to 27 days	13 to 27 days
Occurrence	Common	Uncommon (1%) ³	Uncommon
Locations	Worldwide	Colder climates (northern US, Canada, Europe)	Warm, coastal areas (also sub and tropical Central & South America & Caribbean)
Pathogenic	Very pathogenic: anemia	Rarely pathogenic	Cutaneous larva migrans
Blood per worm per day	adult female: ~40µl; adult male: ~13µl	0.3µl	1 to 2µl
Mouthparts	3 pairs of teeth	cutting plates	1 pair of large; 1 pair of small



¹ www.cpcvet.org

² Bowman, DD. Hookworm Parasites of Dogs and Cats. Compend Contin Educ #2. Vol 14, No. 5, May 1992

³ Prevalence of Canine Parasites Based on Fecal Flotation. Blagburn BL *et al.* Compend Contin Educ Pract Vet 18: 483-509, 1996



Parasites of the **GASTROINTESTINAL TRACT** – NEMATODES



Physaloptera spp.



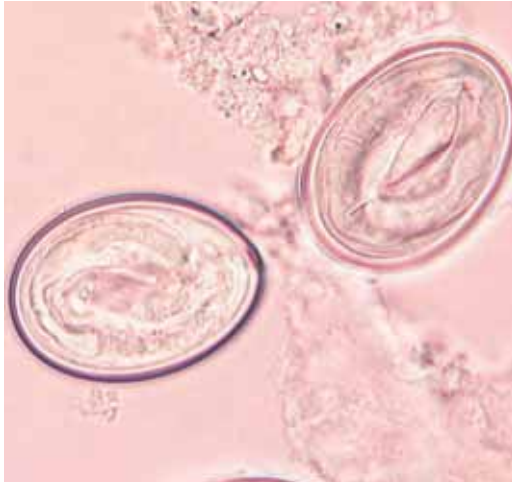

Embryonated eggs of *Physaloptera* spp.
(stomach worm)



Parasites of the **GASTROINTESTINAL TRACT** – NEMATODES



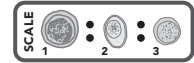

- 1: *T. canis*
2: *T. leonina*
3: *T. cati*

Toxascaris leonina



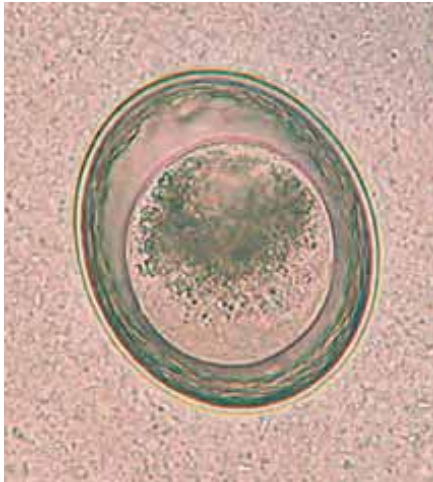

Egg of *T. leonina*



Toxocara canis



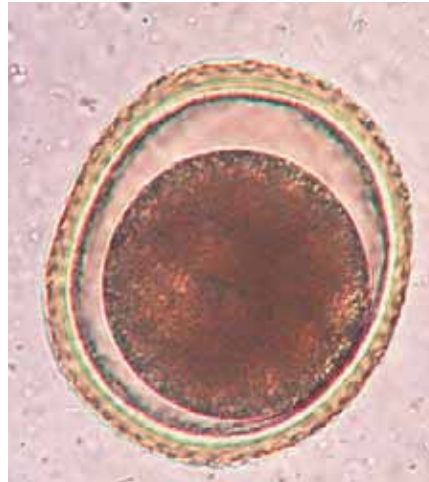

Egg of *T. canis*



Toxocara cati



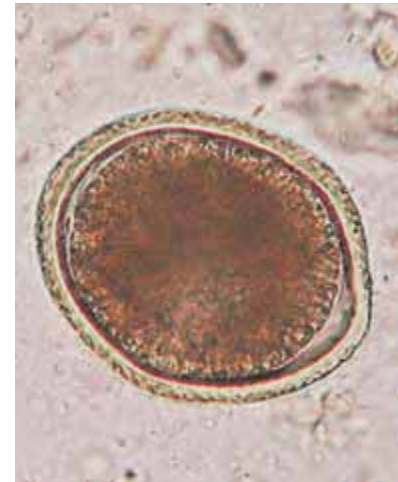

Egg of *T. cati*
Note the size is about 10 percent smaller than the *T. canis* egg.



Parasites of the **GASTROINTESTINAL TRACT** – NEMATODES



1: *B. procyonis*
2: *T. canis*

Baylisascaris procyonis



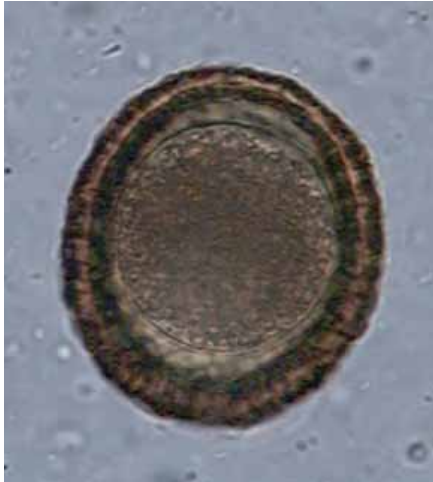

Egg of *B. procyonis*



Toxocara canis



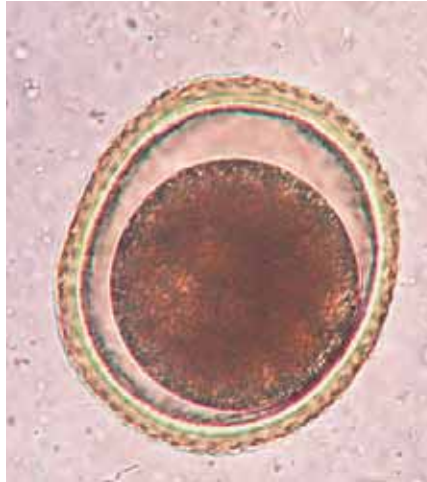

Egg of *T. canis*



Note the similarities.
Differentiation can be made based on size and color, as the egg of *B. procyonis* is roughly three-quarters the size of *T. canis* and typically appears darker.

Parasites of the **GASTROINTESTINAL TRACT** – NEMATODES



Trichuris vulpis



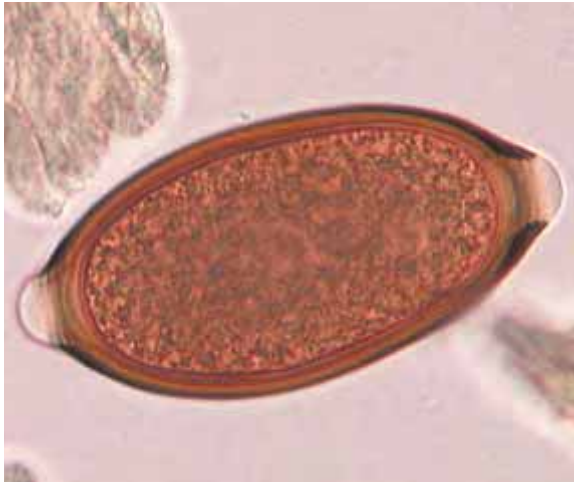

Egg of *T. vulpis*



Trichuris vulpis



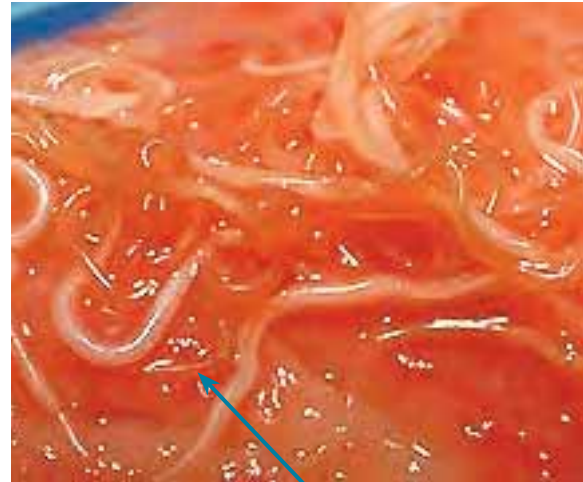

Adults of *T. vulpis*

Note how the whip-like anterior ends are laced through the mucosa.

Parasites of the **GASTROINTESTINAL TRACT** – PROTOZOA



1: trophozoite
2: cyst

Giardia spp.



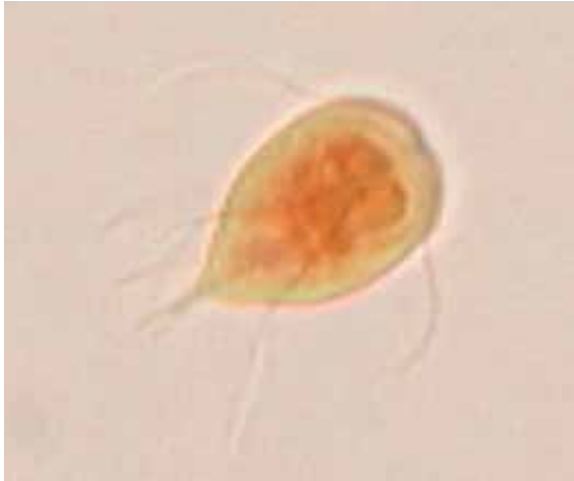

Motile trophozoite of *Giardia* spp.
(iodine stain)



* certain assemblages
may infect humans

Giardia spp.

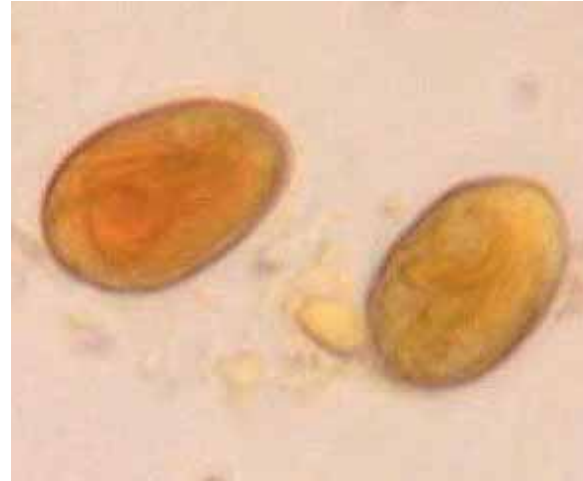

Cyst of *Giardia* spp. (iodine stain)

Parasites of the **GASTROINTESTINAL TRACT** – PROTOZOA



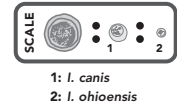

Isospora (Cystoisospora) spp.



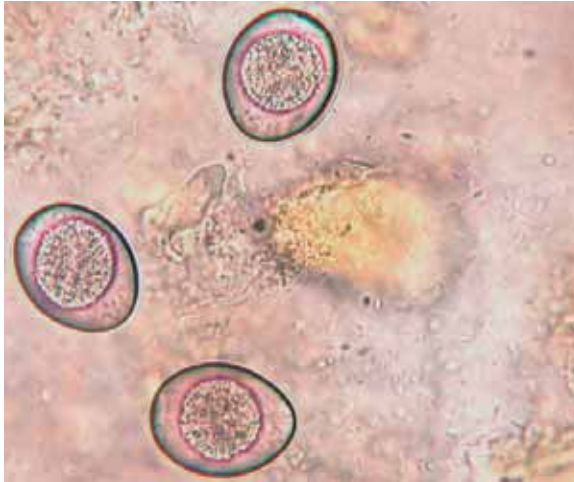

Nonsporulated oocysts of *I. canis*



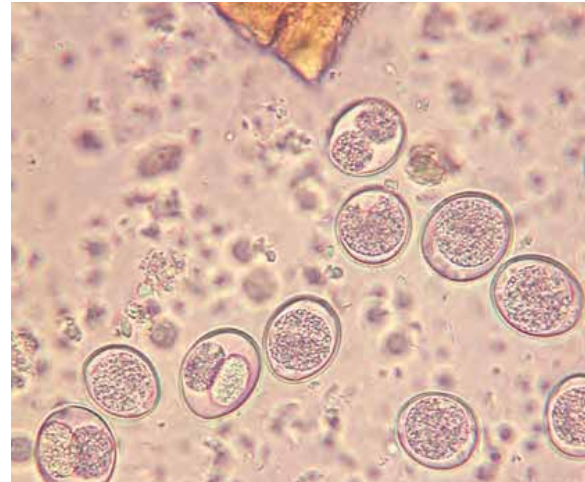

Nonsporulated oocysts of *I. ohioensis*

Parasites of the **GASTROINTESTINAL TRACT** – PROTOZOA

1: *I. felis*
2: *I. rivolta*

Isospora (Cystoisospora) spp.



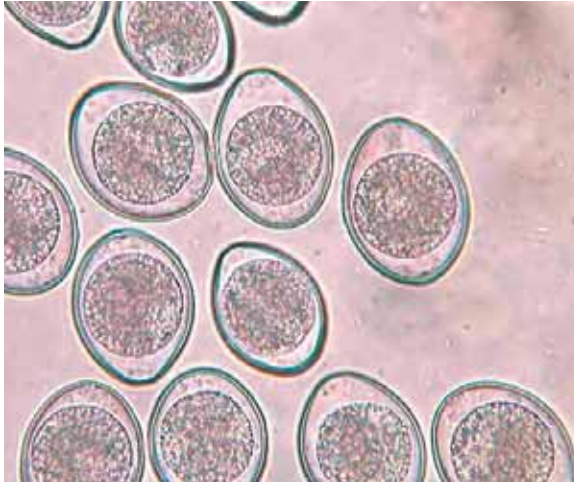

Nonsporulated oocysts of *I. felis*



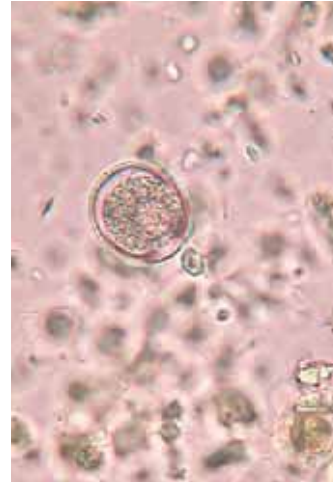

Nonsporulated oocysts of *I. rivolta*



Parasites of the **GASTROINTESTINAL TRACT** – PROTOZOA



1: *T. gondii*
2: *Cryptosporidium* spp.

Toxoplasma gondii



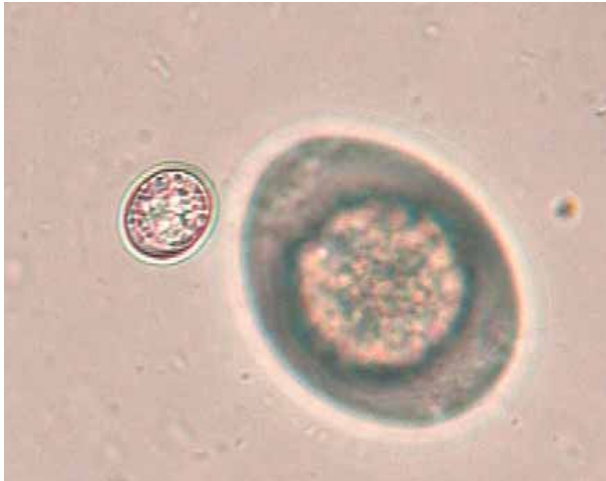

Nonsporulated oocysts of *T. gondii*
Compare the size of *T. gondii* to *I. felis* in the background.



Cryptosporidium spp.



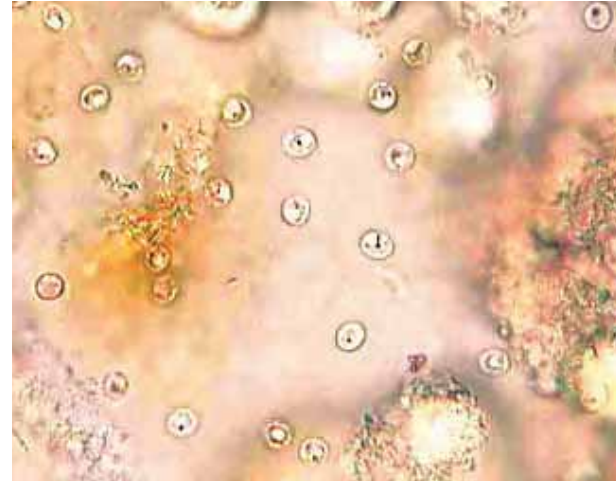

Sporulated oocysts of *Cryptosporidium* spp.



Parasites of the **RESPIRATORY TRACT** – NEMATODES



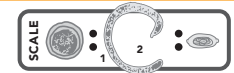

1: *A. abstrusus*
2: *E. aerophilus*

Aelurostrongylus abstrusus



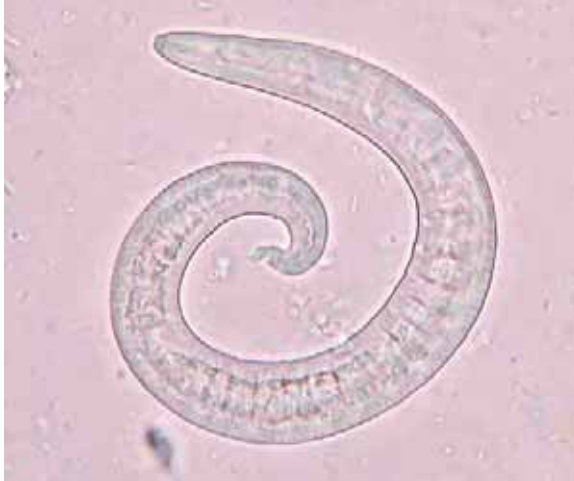

Larva of *A. abstrusus*
Note dorsal appendage on tail of larva.



Eucoleus (Capillaria) aerophilus



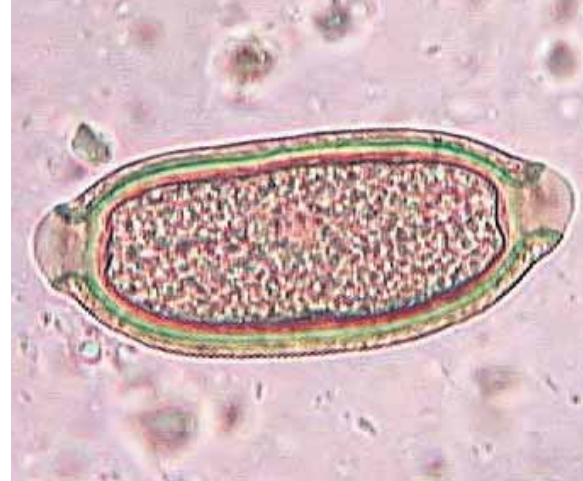

Egg of *E. aerophila*



Parasites of the **RESPIRATORY TRACT** – TREMATODES



Paragonimus kellicotti



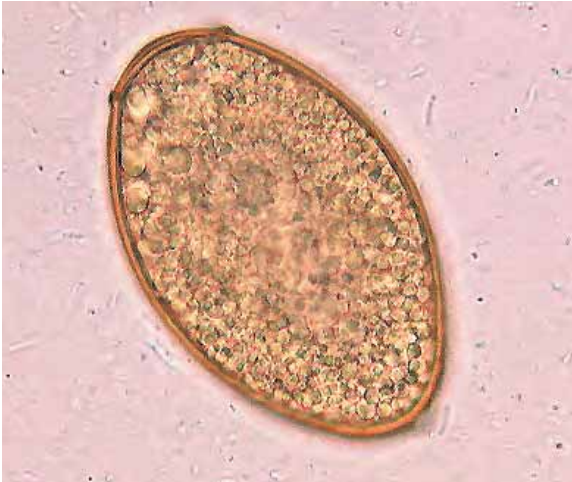

Egg of *P. kellicotti*. Note the collar surrounding the operculum.



Parasites of the **URINARY TRACT** – NEMATODES



1: *P. feliscati*

2: *P. plica*

Pearsonema (Capillaria) feliscati



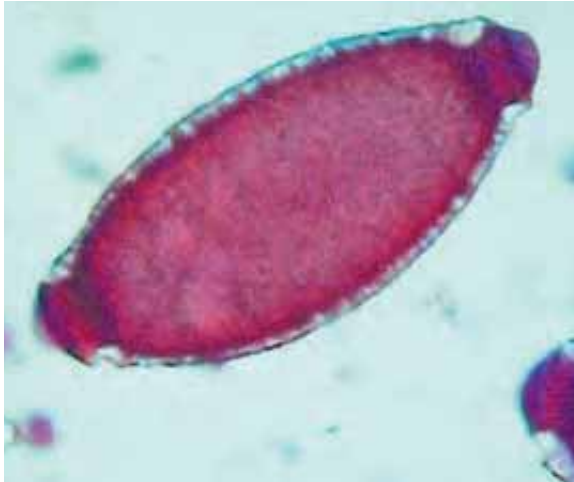

Stained egg of *P. feliscati* from urinary sedimentation



Pearsonema (Capillaria) plica



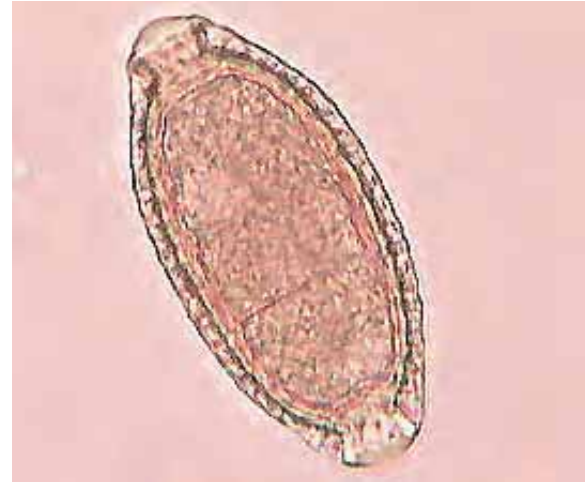

Egg of a *P. plica* from urinary sedimentation



PSEUDOPARASITES

Pseudoparasites

<i>Alternaria</i> spp.	32
Free-living nematode	33
Grain mite egg	34
Planarian	34
Pollen granules	35

Spurious parasite

<i>Monocystis lumbrici</i> or <i>Rhyncocystis pilosa</i> spore	36
---	----



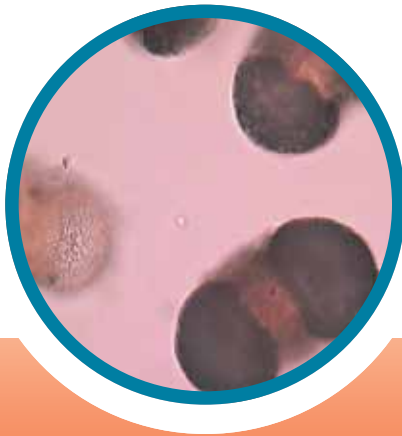

Pseudoparasites are specimens found in feces or blood that are mistaken for parasites. (For the purpose of this manual, only examples of pseudoparasites found in feces are included.) Pseudoparasites can be differentiated from spurious parasites, which are parasites of a host other than the host under examination. For example, dogs and cats often consume feces of other vertebrate animals or consume invertebrates and will sometimes excrete stages of parasites unique to their prey. *Monocystis lumbrici* is an example of a spurious parasite. While it is a true parasite of earthworms, dogs and cats can ingest earthworms, causing *M. lumbrici* to appear in fecal examinations.

PSEUDOPARASITES

INTERNAL PARASITES OF DOGS AND CATS

Alternaria spp.



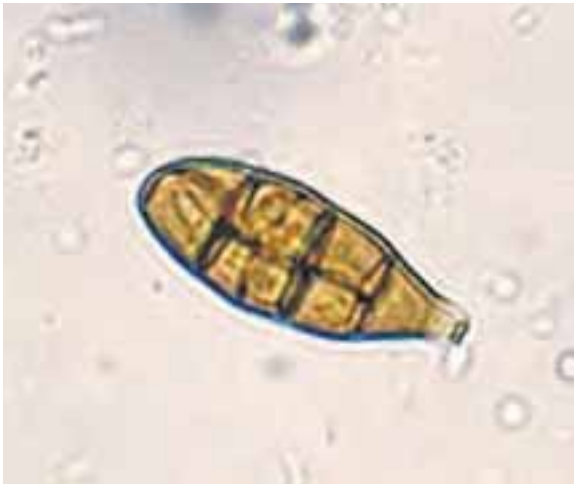

These conidia are common environmental fungal contaminants.

Free-living nematode



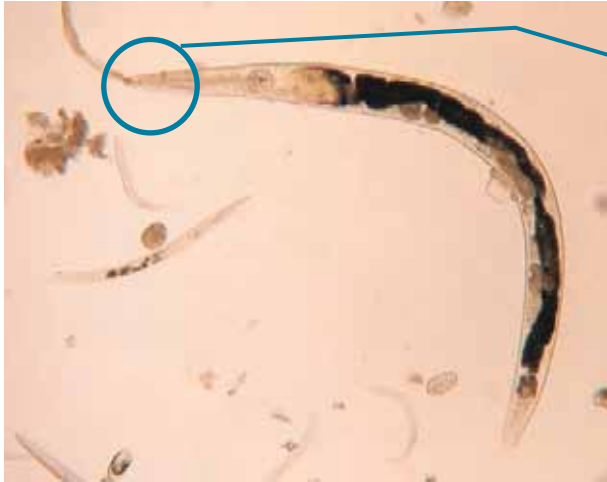

These pseudoparasites are often recovered from feces collected from the ground. Note the bulbed esophagus.

Grain mite egg



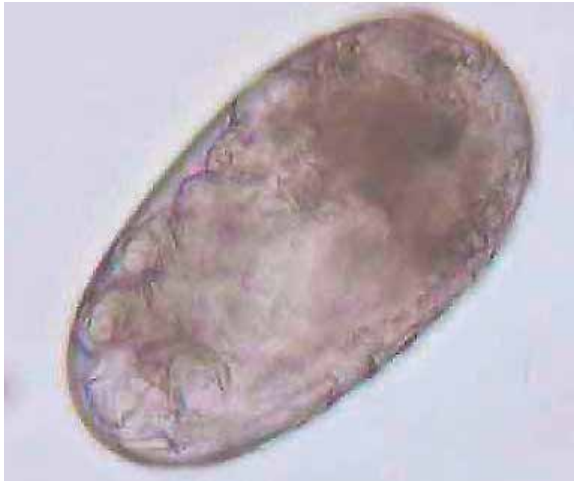

Dogs and cats ingest these eggs by eating mite-infested food. Eggs are often recovered during fecal flotation.

Planarian



This free-living flatworm is not a parasite but crawls into water dishes kept outside. It can then be ingested and is sometimes regurgitated by dogs and cats.

Pollen granules



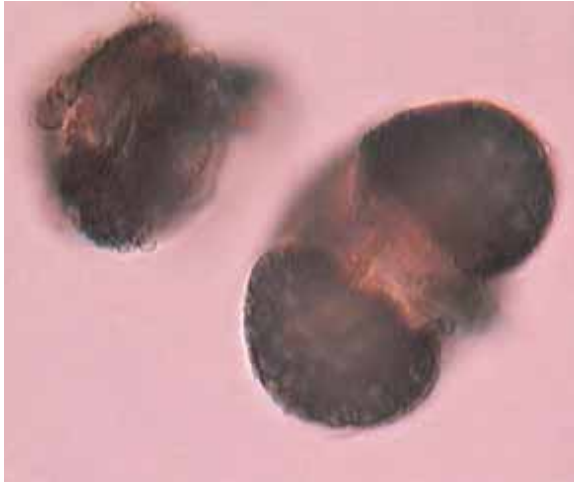

Pine pollen

Pollen granules



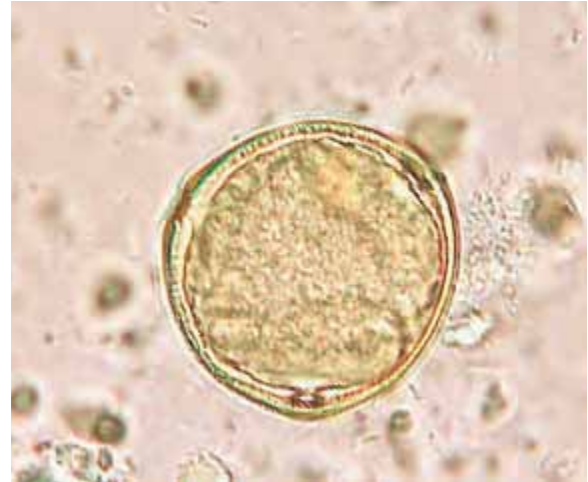

Tree pollen

Monocystis lumbrici or *Rhyncocystis pilosa* spores



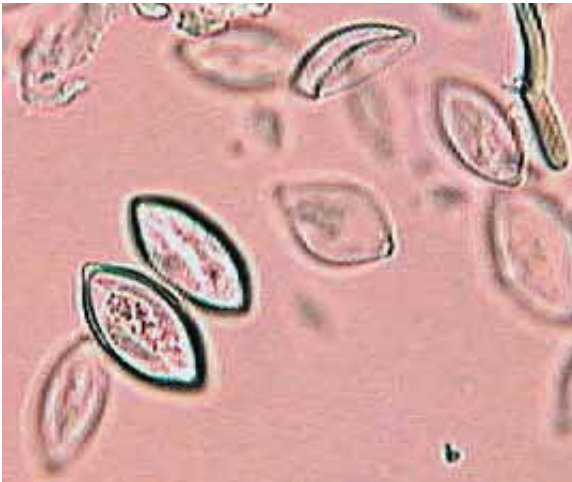

These spurious parasites often infect earthworms; dogs and cats may ingest earthworms. In fecal flotations, the spore is similar in appearance to eggs of *T. vulpis*, although much smaller.

PARASITE LIFE CYCLES

Feline

<i>Aelurostrongylus abstrusus</i>	38
<i>Ancylostoma tubaeforme</i>	39
<i>Dirofilaria immitis</i>	40
<i>Taenia</i> spp.	41
<i>Toxascaris leonina</i>	42
<i>Toxocara cati</i>	43
<i>Uncinaria stenocephala</i>	44

Canine

<i>Ancylostoma caninum</i>	45
<i>Baylisascaris procyonis</i>	46
<i>Dipylidium caninum</i>	47
<i>Dirofilaria immitis</i>	48
<i>Echinococcus granulosus</i>	49
<i>Echinococcus multilocularis</i>	50
<i>Taenia</i> spp.	51
<i>Toxascaris leonina</i>	52
<i>Toxocara canis</i>	53
<i>Trichuris vulpis</i>	54
<i>Uncinaria stenocephala</i>	55

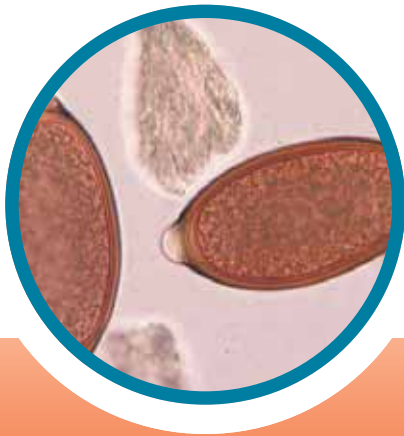

PARASITE LIFE CYCLES

INTERNAL PARASITES OF DOGS AND CATS

AELUROSTRONGYLUS ABSTRUSUS

Prepatent period: 7-9 weeks
Patent period: several years



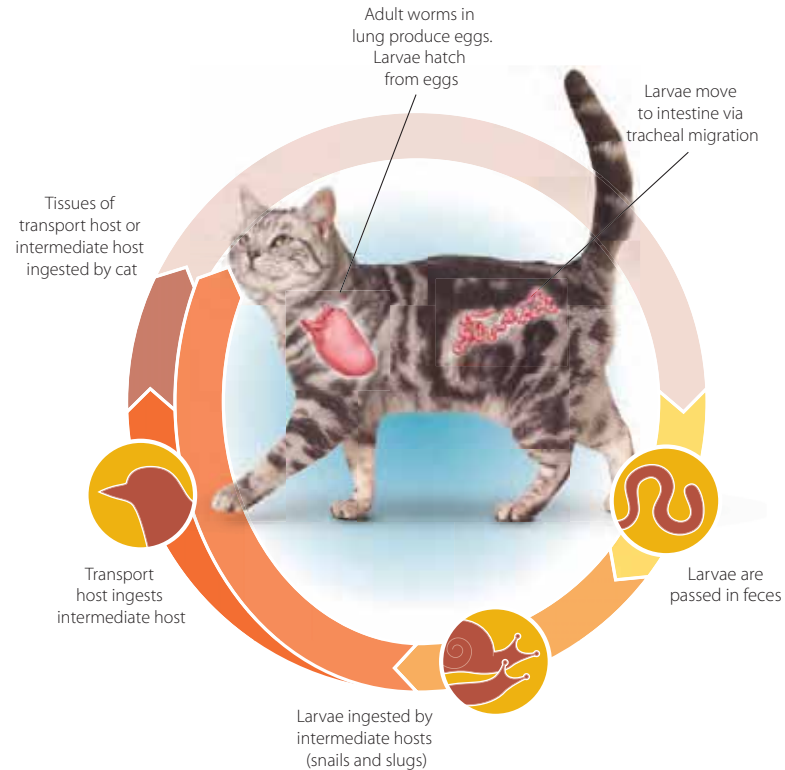

ANCYLOSTOMA TUBAEFORME

Prepatent period: 2-3 weeks

Patent period: can be prolonged depending on immune status

A. tubaeforme: The principal routes of transmission are through ingestion and skin penetration.

Parateric transmission occurs rarely, if at all



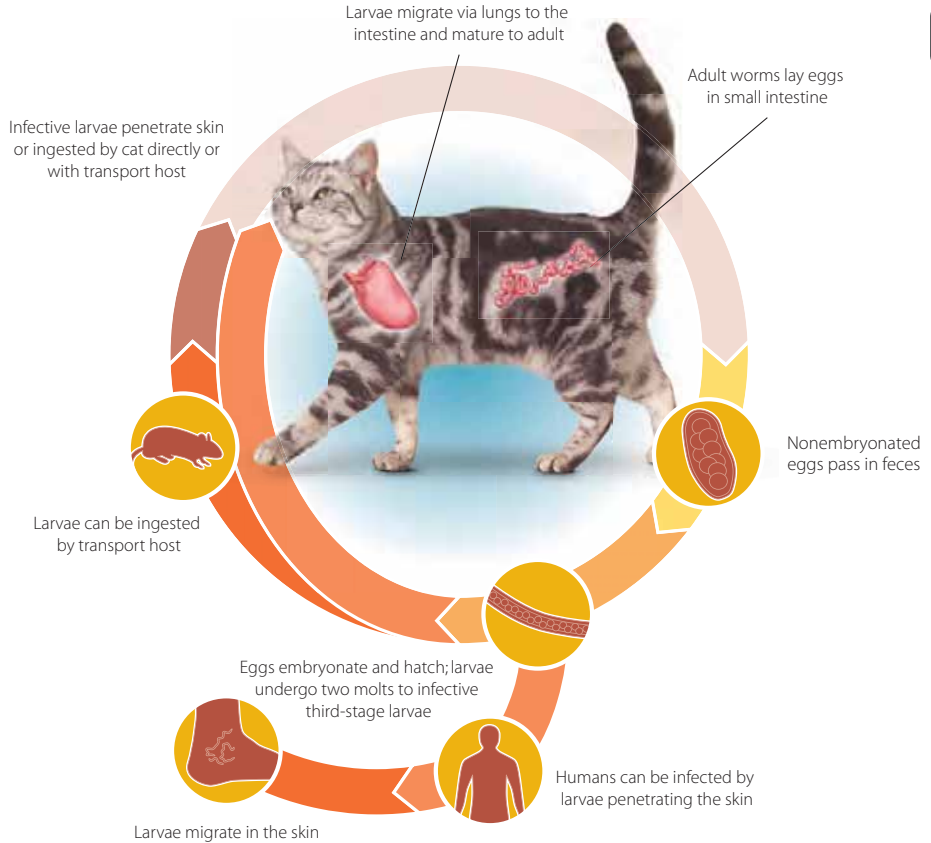

DIROFILARIA IMMITIS

Prepatent period: 6-8 months

Patent period: usually short

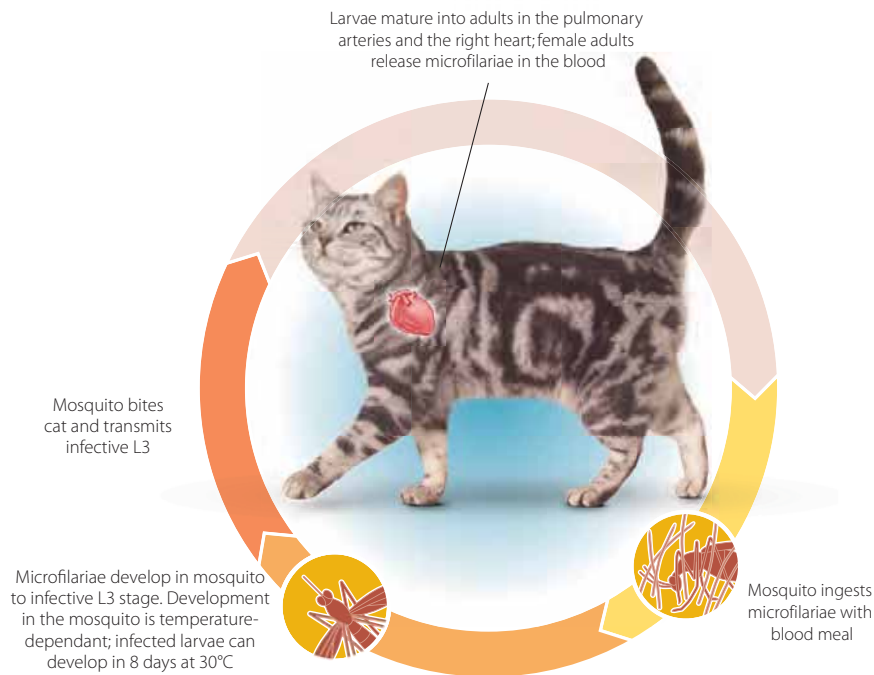

TAENIA spp.

Prepatent period: 4-11 weeks

Patent period: several years

Cats mainly: *Taenia taeniaeformis*



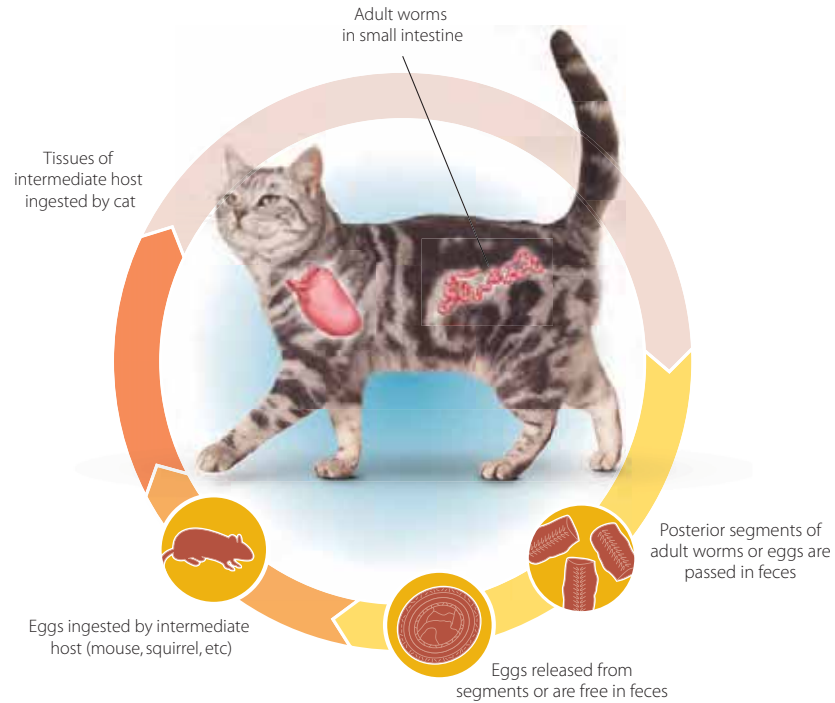

TOXASCARIS LEONINA

Prepatent period: 13 weeks
Patent period: 4-6 weeks



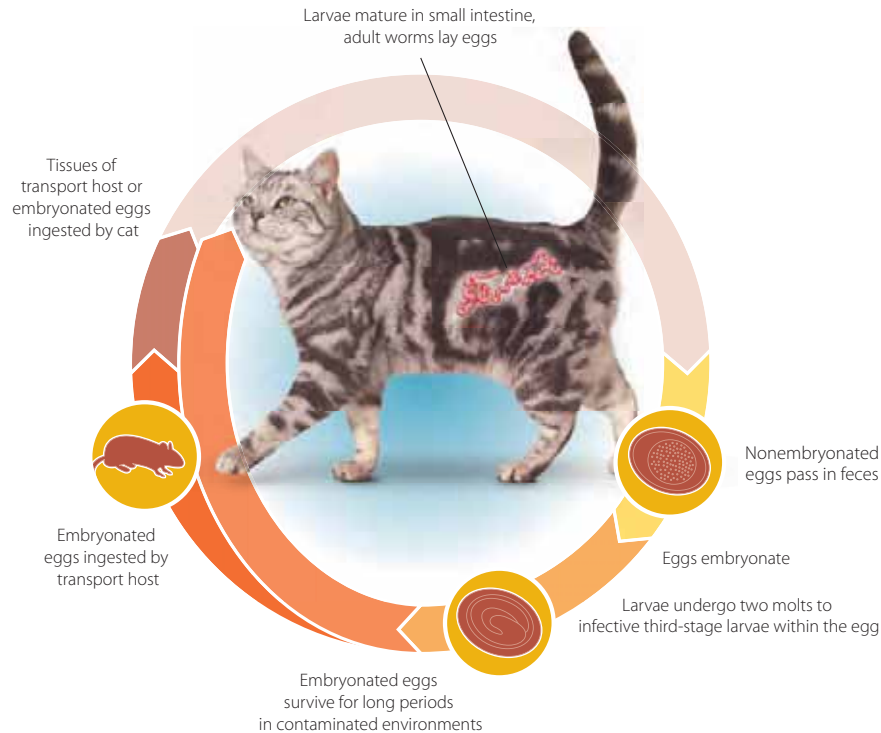

TOXOCARA CATI

Prepatent period: 3-6 weeks

Patent period: 4-6 months



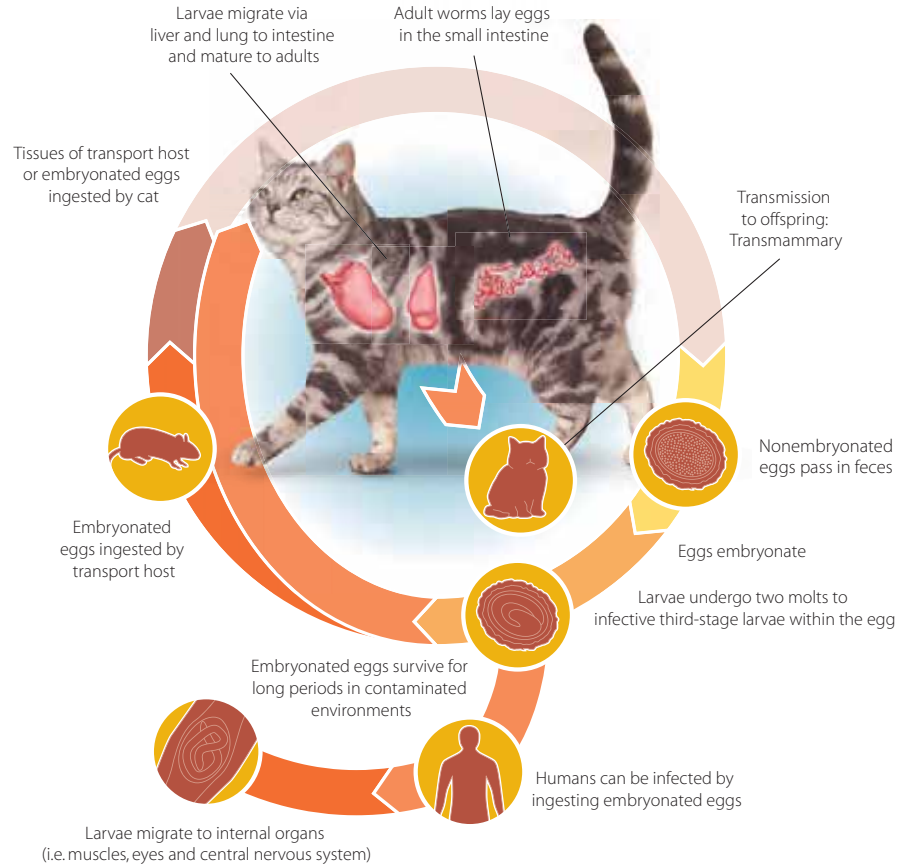

UNCINARIA STENOCEPHALA

Prepatent period: 3-4 weeks

Patent period: can be prolonged depending on immune status



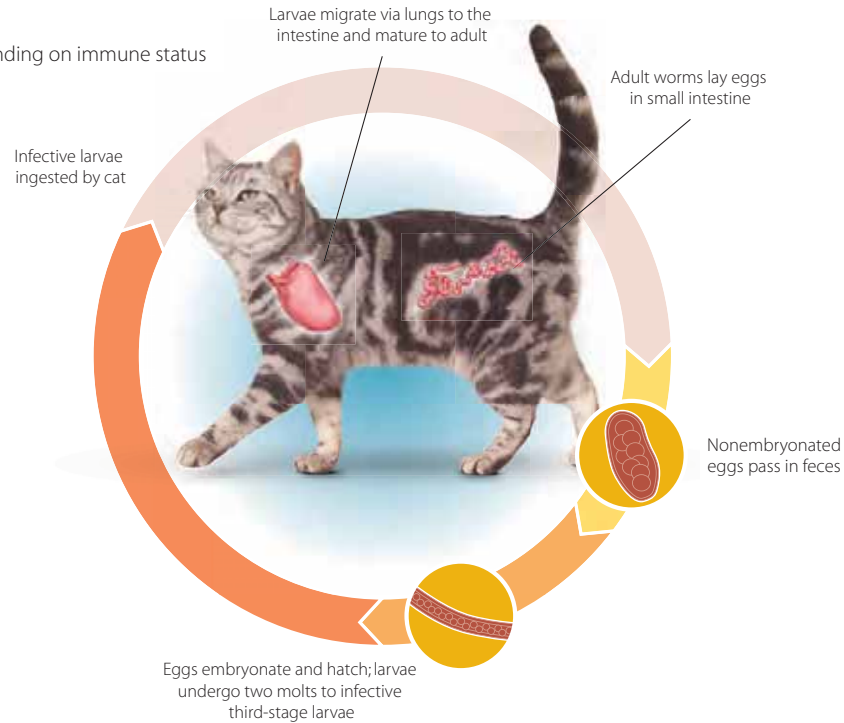

ANCYLOSTOMA CANINUM

Prepatent period: 2-3 weeks

Patent period: 7 months to 2 years, can be prolonged depending on immune status



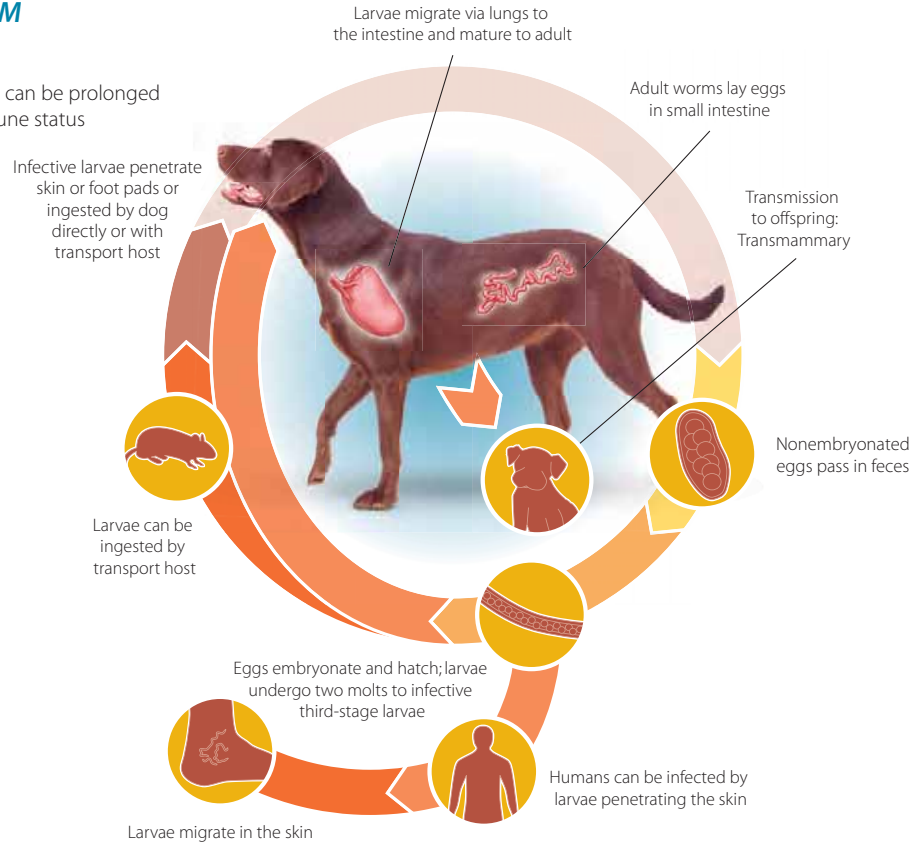

BAYLISASCARIS PROCYONIS

Prepatent period: 8 weeks
Patent period: 4-6 months



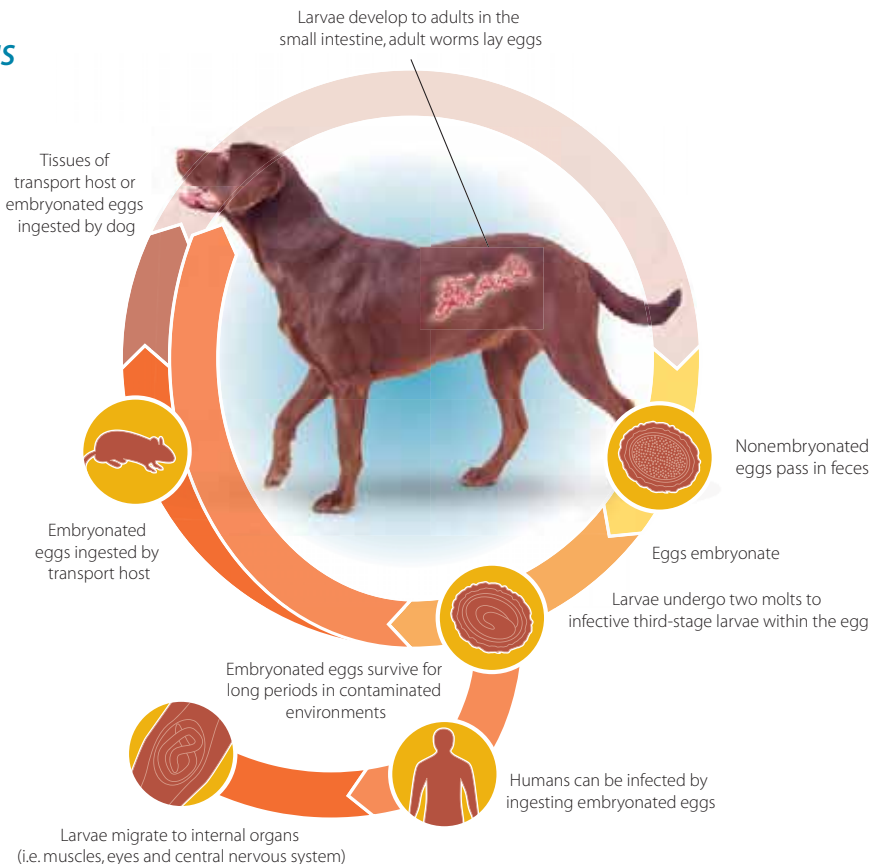

DIPYLIDIUM CANINUM

Prepatent period: 2-3 weeks
Patent period: several months

*On occasion: dog biting lice *Trichodectes canis*



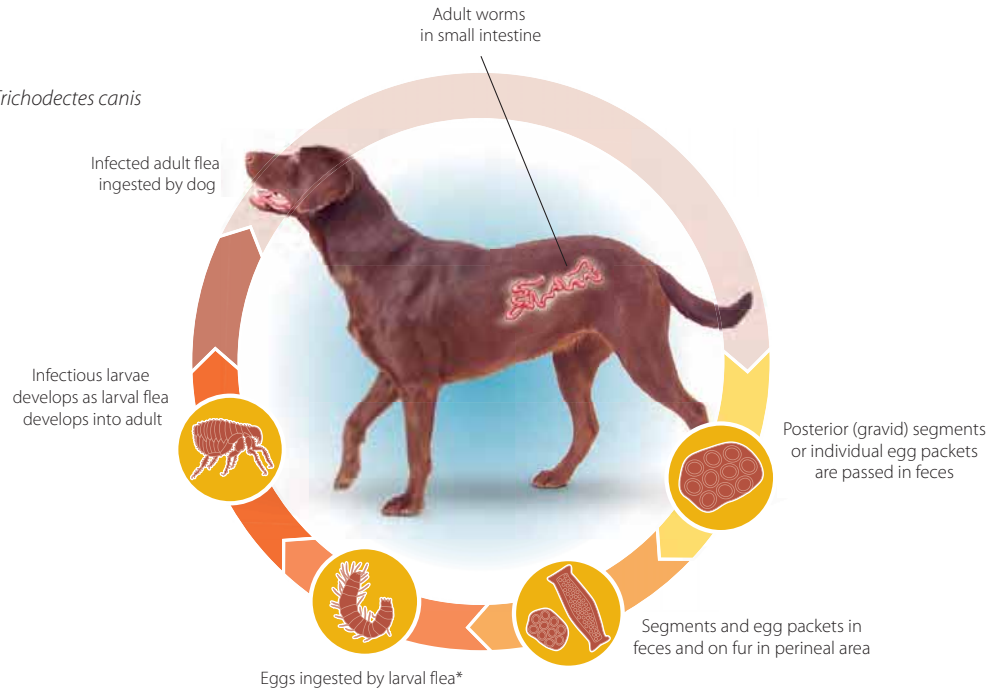

DIROFILARIA IMMITIS

Prepatent period: 6 months

Patent period: several years

Effects of immature heartworms:

Disease associated with *Dirofilaria immitis* may not be limited to mature adult worms. Advancement of L₄ to immature adult heartworm (L₅) begins at 50 days post infection. By day 58 approximately half of the L₄ have become immature adults, and by day 70 all L₄ are now immature adults. These small worms (approx. 1.5 cm) are carried by the flow of blood to the pulmonary arteries. Inflammatory events associated with these and maturing later stages include peri-arthritis, interstitial edema and inflammatory interstitial disease. These immature worms in the pulmonary vessels are not detectable by veterinarians with available heartworm tests.

Effects of adult heartworms:

Presence of adult worms in the right heart and pulmonary arteries results in the more commonly observed disease syndrome. The physical presence of adult worms can lead to inflammation and proliferation of the arterial walls (villous endarteritis). Death of adult worms and resulting embolic worm fragments can trigger a cascade of inflammatory events leading to thrombosis and decreased blood flow to the lungs. In severe, long- standing infections, ventricular hypertrophy and classical right heart failure are observed.

Note: Infective larvae reach the heart and lungs about 3 months after being transmitted to the animal by a bite from a carrier mosquito. A positive blood test will be achieved after 6–6.5 months, when infective larvae have matured into adult heartworms.



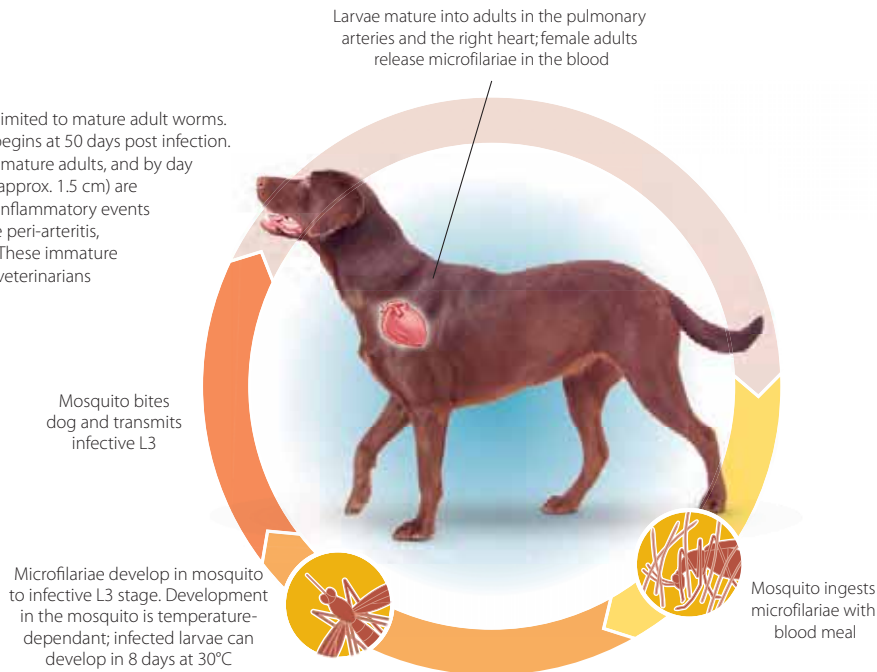

ECHINOCOCCUS GRANULOSUS

Prepatent period: 45 days

Patent period: several months



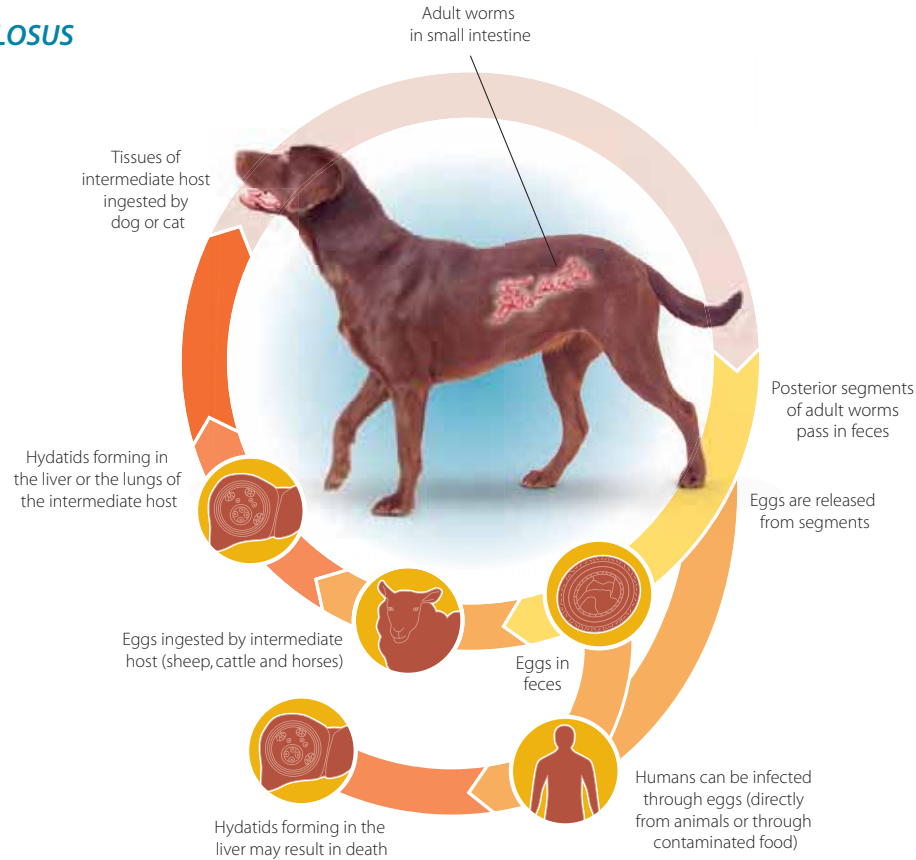

ECHINOCOCCUS MULTILOCULARIS

Prepatent period: 28 days

Patent period: several months



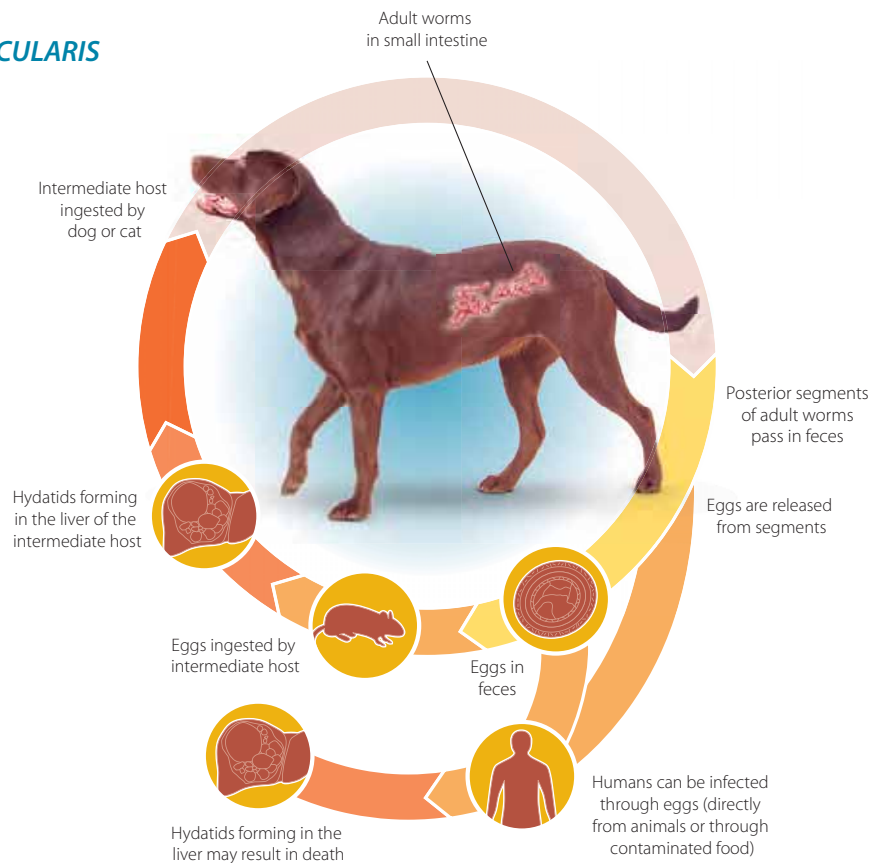

TAENIA spp.

Prepatent period: 4-10 weeks

Patent period: 1 month to several years



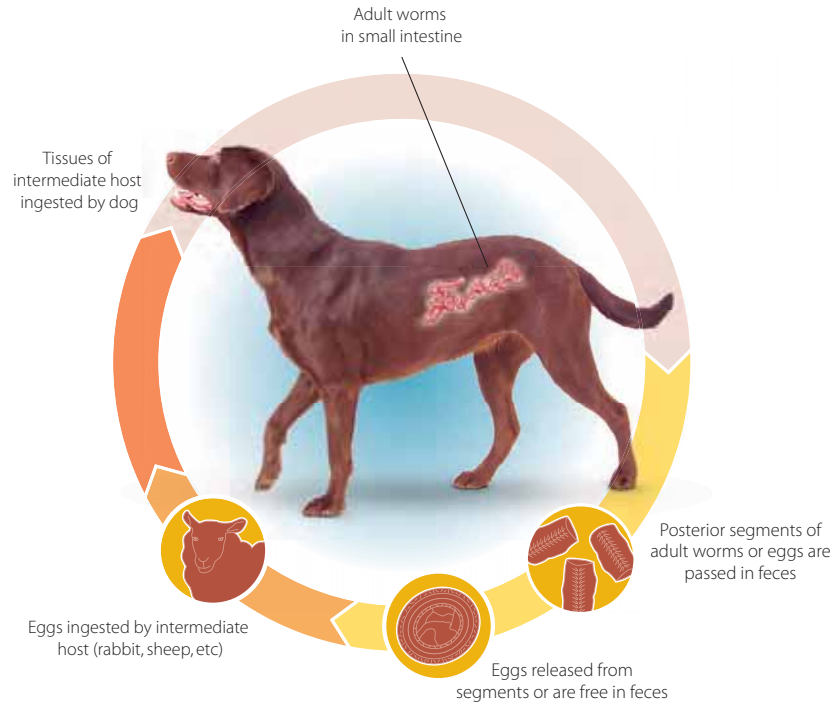

TOXASCARIS LEONINA

Prepatent period: 8 weeks
Patent period: 4-6 months



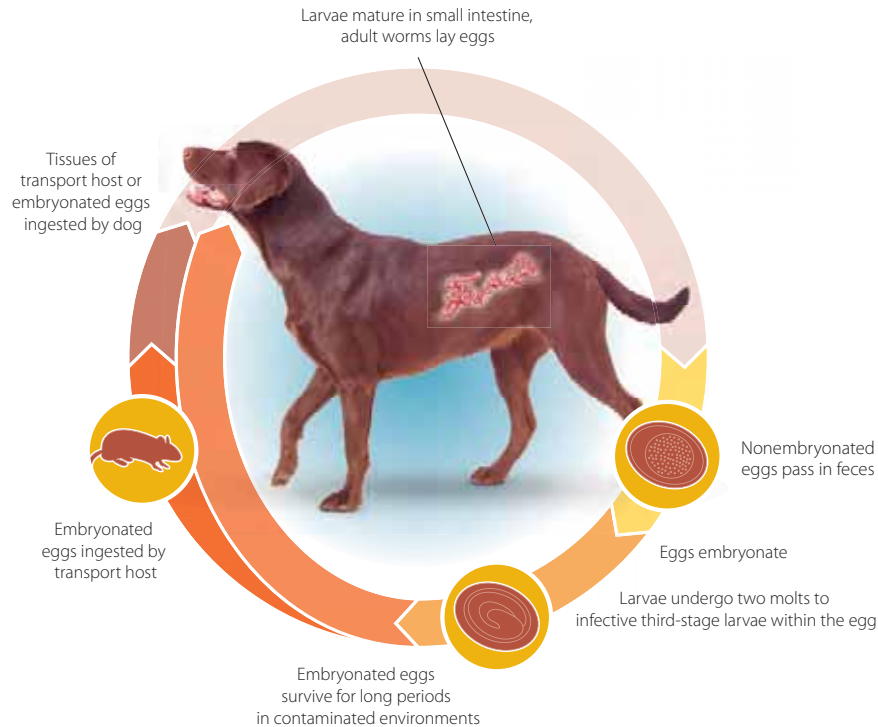

TOXOCARA CANIS

Prepatent period: 21 days after transplacental infection
 27-35 days after lactogenic infection
 3-4 weeks after egg infection
 Patent period: 4-6 months



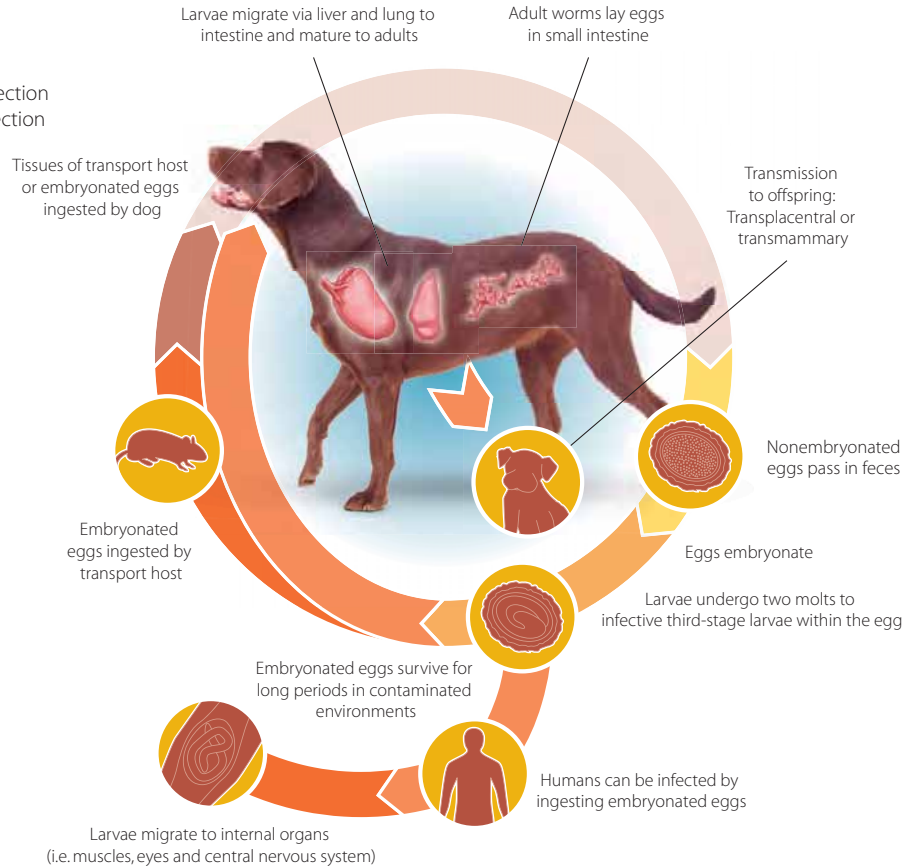

TRICHURIS VULPIS

Prepatent period: 8 weeks
Patent period: up to 18 months



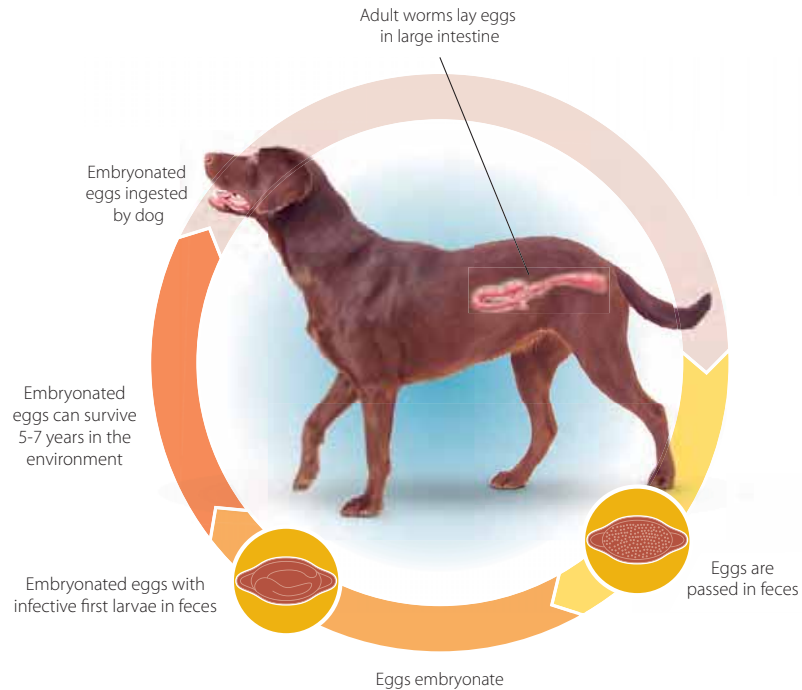

UNCINARIA STENOCEPHALA

Prepatent period: 3-4 weeks

Patent period: can be prolonged depending on immune status



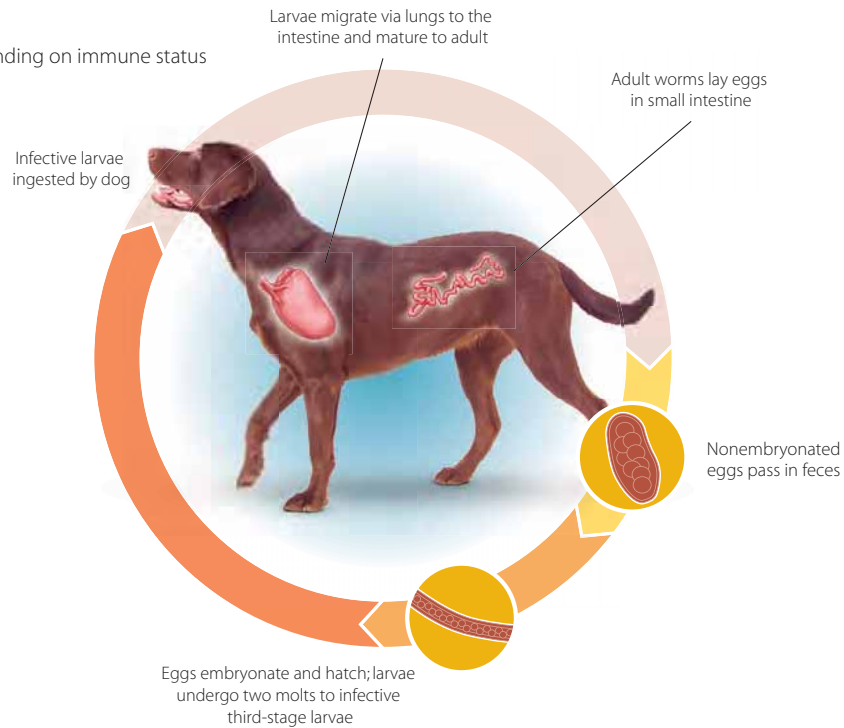

PARASITE PREVALENCE

- Intestinal parasites are present in all regions of the United States
- How prevalent are the most common canine and feline parasites?



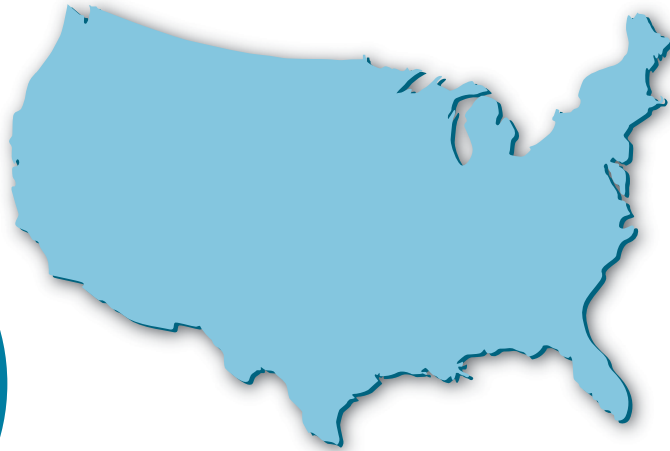

PARASITE PREVALENCE

INTERNAL PARASITES OF DOGS AND CATS

2009 US Canine Parasite Prevalence Survey (n=4,015)

Are you seeing parasite prevalence similar to the national prevalence demonstrated below?

Parasite	National Prevalence ¹
Hookworm <i>A. caninum</i>	33.3%
Roundworm <i>T. canis</i>	13.2%
Whipworm <i>T. vulpis</i>	19.4%

Note that the National Prevalence of whipworms is greater than that of roundworms

Intestinal parasites are prevalent in all regions of the United States.

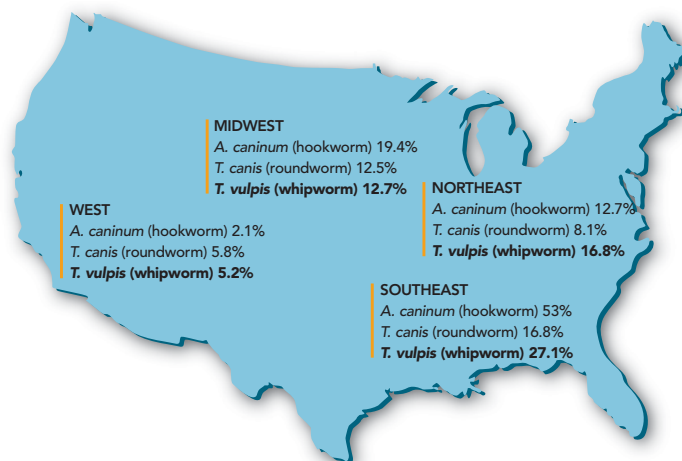

¹ Blagburn BL: World Association for the Advancement of Veterinary Parasitology, Calgary, CANADA, August 9-13, 2009. Sponsored by Bayer Animal Health

2009 US Feline Parasite Prevalence Survey (N=1,808)

Are you seeing parasite prevalence similar to the national prevalence demonstrated below?

Parasite	National Prevalence ¹
Roundworm <i>Toxacara cati</i>	21.6%
Hookworm <i>Ancylostoma tubaeforme</i>	8.6%



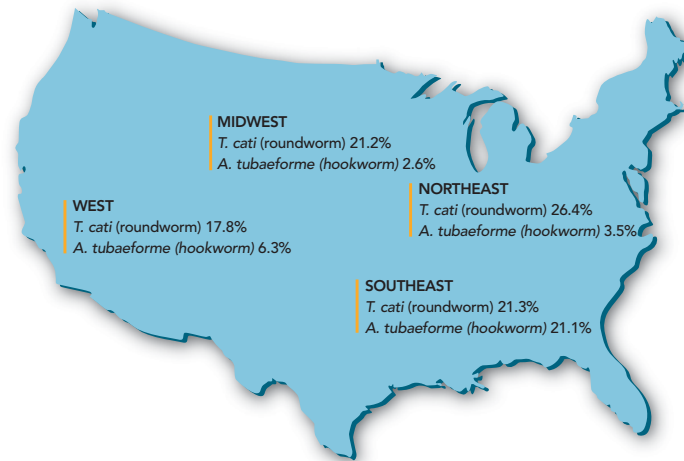

¹ Blagburn BL: World Association for the Advancement of Veterinary Parasitology, Calgary, CANADA, August 9-13, 2009. Sponsored by Bayer Animal Health

DIAGNOSTIC TECHNIQUES

Direct smear	62
Sedimentation	63
Flotation	64
Centrifugation	65



Do not underestimate the importance of accurately conducting fecal examinations. Internal parasites that can be detected by fecal examination remain prevalent in U.S. dogs and cats; some of these are important zoonotic agents.

The following descriptions will help you choose the most appropriate diagnostic procedure. You will also find guidelines and techniques to help achieve the greatest success while conducting these procedures.

Direct smear

The direct smear technique is most appropriate when:

- You suspect protozoa that can be demonstrated as active motile stages (e.g., *Giardia* or trichomonads).
- You suspect a parasite that passes motile larval stages in feces.
- Flotation solution might distort the parasite stages you wish to detect.

Notes:

Many larvae also can be recovered in a flotation procedure.

The direct smear procedure is convenient and fast, but has low sensitivity due to the small amount of feces used and the amount of debris on the slide.

Direct smear procedure:

1. Apply a small amount of fresh feces to water or saline solution on a slide and mix thoroughly.
2. Add a coverslip.
3. Examine the entire slide. Thickness of the smear should allow reading newsprint placed beneath it.

Note:

Iodine can be added to the direct smear at the coverslip margin to stain motile protozoa, cysts or larvae—or for flotation techniques, the coverslip can be added to a drop of iodine already placed on the slide.

Sedimentation

Sample preparation for sedimentation

Simple straining procedures can separate large debris from parasites and from smaller debris.

1. Mix feces thoroughly with water in a clean disposable cup.
2. Pour the mixture through a metal strainer (preferred) or gauze sponges into a second clean cup.
3. Add the strained mixture to a tube.



The sedimentation procedure is most appropriate when:

- Parasite stages are too heavy to float in standard flotation solutions (e.g., heavy operculated fluke eggs or larvae of lungworms).
- Flotation solutions may distort the parasite stages you wish to detect.

Notes:

Centrifuging sedimentation samples can increase test speed and improve performance.

Some larvae can be recovered in a flotation procedure.

A sedimentation preparation can be difficult to read due to large amounts of debris on the slide.

Sedimentation procedure:

1. Centrifuge or let preparation stand until sediment forms.
2. Remove most of the liquid above the sediment.
3. Place a drop of the sediment on a slide, then add a coverslip and examine.

Simple flotation

Flotation solution guidelines

- Desired specific gravity of a fecal flotation solution is 1.18–1.20, measured with a hydrometer.
- Common parasite eggs have specific gravities between 1.06 and 1.20.
- Remember that simple flotation may underestimate or misdiagnose low parasite burdens.

Sample preparation for flotation

Simple straining procedures can separate large debris from parasites and from smaller debris.

1. Mix feces thoroughly with flotation solution in a clean disposable cup. Try to use at least 1 gram of fresh feces (a cube about ½ inch on each side; a fecal loop sample is about 0.1 gram).
2. Pour the mixture through a metal strainer (preferred) or gauze sponges into a second clean cup.
3. Add the strained mixture to a tube.

Simple flotation is most appropriate when:

- You want better sensitivity than can be provided in a direct smear.
- A centrifuge is not available or feasible.

Notes:

Simple flotation improves sensitivity over direct smear when a small amount of feces is being tested.

Simple flotation provides less sensitivity than flotation using centrifugation.

Simple flotation procedure:

1. Mix feces and flotation solution (see sidebar at left) and pour into a tube.
2. Add flotation solution to form a meniscus.
3. Add coverslip and wait 15 minutes.
4. Remove coverslip, place on slide and examine.

Centrifugal Flotation

¹Dryden MW et al.
"Comparison of common
fecal flotation techniques
for the recovery of parasite
eggs and oocysts."
Veterinary Therapeutics.
2005; 6(1): 15-21.

Comparison of Common Fecal Flotation Techniques for the Recovery of Parasite Eggs and Oocysts

M. W. Dryden, P.A. Payne, R. Ridley, and V. Smith

A variety of procedures are available to detect parasite eggs or oocysts in feces. This study compared the efficacy of simple flotation, a commercial assay, and various centrifugation techniques and three common flotation solutions. Results indicate that centrifugation consistently recovered more eggs than other methods. Proper technique is critical, including ensuring that the specific gravity of the flotation solution is correct and allowing the sample to stand for a sufficient amount of time before examining the coverslip. Because of the zoonotic health risks of many companion animal parasites, veterinarians and their staff should better utilize fecal examinations in their routine diagnostic plan.

Veterinary Therapeutics Vol. 6, No. 1, Spring 2005

Intestinal parasites can be difficult to diagnose.

In a recent study¹ comparing direct smear, Ovassay, and centrifugation techniques, the results showed a wide disparity in how often each test failed to detect the eggs:

Technique	Whipworm false negatives	Roundworm false negatives	Hookworm false negatives
Direct smear	92.61%	85.38%	72.82%
Ovassay	32.02%	25.88%	4.85%
Centrifugation	4.93%	10.53%	0.97%

Note the reduction of whipworm false negatives when comparing direct smear to centrifugation..



Centrifugal flotation

Flotation solution guidelines

- Desired specific gravity of a fecal flotation solution is 1.18–1.20, measured with a hydrometer.
- Common parasite eggs have specific gravities between 1.06 and 1.20.

Sample preparation for flotation

Simple straining procedures can separate large debris from parasites and from smaller debris.

1. Mix feces thoroughly with flotation solution in a clean disposable cup. Try to use at least 1 gram of fresh feces (a cube about ½ inch on each side; a fecal loop sample is about 0.1 gram).
2. Pour the mixture through a metal strainer (preferred) or gauze sponges into a second clean cup.
3. Add the strained mixture to a tube.

Centrifugal flotation is most appropriate when:

- Sensitivity is the most important criteria in selecting a fecal examination procedure.

Notes:

Increased test sensitivity will improve accuracy in recovering fecal stages from animals with low parasite burdens.

Centrifugal flotation is the most sensitive fecal concentration procedure available to the veterinarian.

Centrifugal flotation procedure with a swinging bucket centrifuge:

1. Mix feces and flotation solution (see sidebar at left) and pour into a centrifuge tube.
2. Place sample in centrifuge tube holder.
3. Add flotation solution to form a meniscus and place a coverslip on the tube.
4. Spin at 1,200 rpm for 10 minutes.
5. Stop centrifuge, remove coverslip, place on slide and examine.

Centrifugal flotation procedure with a fixed-angle centrifuge:

1. Mix feces and flotation solution (see sidebar at left) and pour into a centrifuge tube, filling to within 1/2 to 1 inch of the top.
2. Place sample in centrifuge tube holder.
3. Spin at 1,200 rpm for 5 minutes.
4. Stop centrifuge, place sample upright in a tube holder and add flotation solution to form a meniscus.
5. Add a coverslip and let stand for 10 minutes.
6. Remove coverslip, place on slide and examine.

Common fecal flotation solutions

Flotation	Specific Gravity	Preparation (hot water)	Comments
Water	1.00 (standard for comparison)	Not applicable	Not applicable
Sodium chloride	1.20	approx. 400 g/liter	Inexpensive; forms crystals on slide.
Sodium nitrate	1.18–1.20	approx. 400 g/liter	Good all-purpose solution; forms crystals on slide.
Zinc sulfate	1.18–1.20	approx. 371 g/liter	Good all-purpose solution; excellent for protozoa. Best general-purpose specific gravity = 1.18–1.20; forms crystals on slide.
	1.29	approx. 700 g/liter	Will levitate heavy debris and parasites. Forms crystals more rapidly.
Magnesium sulfate	1.27	approx. 500 g/liter	Good all-purpose solution. Will levitate heavy debris and parasites.
Sheather's sucrose	1.27	approx. 1,278 g/liter	Excellent all-purpose solution; Add 6 ml phenol or formaldehyde to inhibit microbial growth; sticky solution attracts flies and other pests; this viscosity requires longer incubation time in simple flotation. Does not crystallize or distort specimens if samples are held.

67



Specific gravities of selected parasites of companion animals*

Parasite	Common Name	Specific Gravity
<i>Ancylostoma</i> spp.	hookworm	1.06
<i>Physaloptera</i> spp.	stomach worm	1.24
<i>Taenia</i> spp.	taeniid tapeworm	1.23
<i>Toxocara canis</i>	canine roundworm	1.09
<i>Toxocara cati</i>	feline roundworm	1.10
<i>Trichuris vulpis</i>	canine whipworm	1.15

*Modified from Payne PA and Dryden MW. *DVM Best Practices*, March 2003, pp. 8–11.

CAPC GUIDELINES



The Companion Animal Parasite Counsel (CAPC) is an independent counsel of U.S. veterinary, governmental, and association thought leaders brought together to create guidelines for optimal control of internal and external parasites. These guidelines have been developed to protect the health of pets, enhance the safety of the public, and preserve the bond between pets and people. Veterinarians and pet owners must take measures to protect pets from parasitic infections. Veterinarians, pet owners, and physicians should work together to reduce the risks associated with zoonotic transmission of parasitic diseases. Important preventive measures include:

practicing good personal hygiene; controlling pet parasite infections through internal and external parasite treatment and control; minimizing exposure of children to potentially contaminated environments; cleaning up pet feces regularly to reduce environmental contamination with infective parasite stages; and understanding and communicating parasitic infection risks and effective control measures.

For more information on CAPC, go to www.capcvet.org.



GUIDELINES FOR CONTROLLING PARASITES IN DOGS AND CATS

Administer year-round treatment with broad-spectrum heartworm anthelmintics that have activity against parasites with zoonotic potential.

Administer preventive flea and/or tick products as soon after birth as possible (consistent with label claims) for the life of the pet.

- Conduct annual physical examination with complete history.
- Conduct periodic (annual is ideal) heartworm infection testing in dogs and periodic testing in cats.
- Feed pets cooked or prepared food (not raw meat) and provide fresh, potable water.

- Conduct fecal examinations two to four times during the first year of life and one to two times per year in adults, depending on patient health and lifestyle factors.
- Administer anthelmintic treatment of puppies at 2, 4, 6 and 8 weeks of age, followed by administration of a monthly preventive.
- Administer biweekly anthelmintic treatment of kittens between 3 and 9 weeks of age, followed by administration of a monthly preventive.
- Treat nursing bitches and queens along with their offspring.
- Tailor parasite prevention programs to geographic, seasonal and lifestyle factors.

In the absence of optimal year-round heartworm preventive/intestinal parasite combination products, use the following protocol:

- Deworm puppies and kittens at 2, 4, 6 and 8 weeks of age and then again monthly until 6 months of age.
- In kittens, begin biweekly anthelmintic treatment between 3 and 9 weeks of age and then treat monthly until 6 months of age.
- Conduct fecal examinations two to four times a year in adult pets, depending on patient health and lifestyle factors, and treat with appropriate parasiticides.
- Test for heartworm status yearly in dogs and/or before starting preventive medications.

For additional resources please visit the following websites:

www.students.novartis.us

www.growingupwithpets.com

www.ah.novartis.com

www.heartwormsociety.org

www.capcvet.org

www.cdc.gov

71



Parasites	Identification	Life Cycles
<i>Acanthocheilonema (Dipetalonema) reconditum</i>	6	
<i>Aelurostrongylus abstrusus</i>	28	38
<i>Ancylostoma caninum</i>	16	45
<i>Ancylostoma tubaeforme</i>	17	39
<i>Baylisascaris procyonis</i>	22	46
<i>Cryptosporidium</i> spp.	27	
<i>Dipylidium caninum</i>	10	47
<i>Dirofilaria immitis</i>	7	40,48
<i>Echinococcus granulosus</i>	14	49
<i>Echinococcus multilocularis</i>	14	50
<i>Eucoleus (Capillaria) aerophila</i>	28	
<i>Giardia</i> spp.	24	
<i>Isospora (Cystoisospora)</i> spp.	25	
<i>Paragonimus kellicotti</i>	29	
<i>Pearsonema (Capillaria) feliscati</i>	30	
<i>Pearsonema (Capillaria) plica</i>	30	
<i>Physaloptera</i> spp.	20	
<i>Taenia</i> spp.	15	41,51
<i>Toxascaris leonina</i>	21	42,52
<i>Toxocara canis</i>	21	53
<i>Toxocara cati</i>	21	43
<i>Toxoplasma gondii</i>	27	
<i>Trichuris vulpis</i>	23	54
<i>Uncinaria stenocephala</i>	18	44,55

Pseudoparasites	Identification
<i>Alternaria</i> spp.	32
Free-living nematode	33
Grain mite egg	34
Planarium	34
Pollen granules	35
Spurious Parasite	Identification
<i>Monocystis lumbrici</i> or <i>Rhynococystis pilosa</i> spore	36

